

Durham Research Online

Deposited in DRO:

19 February 2014

Version of attached file:

Accepted Version

Peer-review status of attached file:

Peer-reviewed

Citation for published item:

Sprengelmeyer, R. and Atkinson, A.P. and Sprengelmeyer, A. and Mair-Walther, J. and Jacobi, C. and Wildemann, B. and Dittrich, W.H. and Hacke, W. (2010) 'Disgust and fear recognition in paraneoplastic limbic encephalitis.', *Cortex.*, 46 (5). pp. 650-657.

Further information on publisher's website:

<https://doi.org/10.1016/j.cortex.2009.04.007>

Publisher's copyright statement:

This is the author's version of a work that was accepted for publication in *Cortex*. Changes resulting from the publishing process, such as peer review, editing, corrections, structural formatting, and other quality control mechanisms may not be reflected in this document. Changes may have been made to this work since it was submitted for publication. A definitive version was subsequently published in *Cortex*, Volume 46, Issue 5, May 2010, Pages 650-657, 10.1016/j.cortex.2009.04.007

Additional information:

Use policy

The full-text may be used and/or reproduced, and given to third parties in any format or medium, without prior permission or charge, for personal research or study, educational, or not-for-profit purposes provided that:

- a full bibliographic reference is made to the original source
- a [link](#) is made to the metadata record in DRO
- the full-text is not changed in any way

The full-text must not be sold in any format or medium without the formal permission of the copyright holders.

Please consult the [full DRO policy](#) for further details.

Disgust and fear recognition in paraneoplastic limbic encephalitis

Reiner Sprengelmeyer^{1,2*}, Anthony P. Atkinson³, Anke Sprengelmeyer¹, Johanna Mair-Walther², Christian Jacobi², Brigitte Wildemann², Winand H. Dittrich⁴, and Werner Hacke²

¹School of Psychology, University of St. Andrews, Scotland, UK

²Department of Neurology, University of Heidelberg, Germany

³Department of Psychology, University of Durham, England, UK

⁴School of Psychology, University of Hertfordshire, England, UK

Running head: Disgust and fear recognition in PNLE

Competing interests: none

Keywords: basic emotions, disgust, facial expression, fear, paraneoplastic limbic encephalitis

Correspondence to: R. Sprengelmeyer
School of Psychology
University of St. Andrews
South Street
St. Andrews KY16 9JP
Scotland
E-mail: rhs3@st-andrews.ac.uk

Abstract

Paraneoplastic limbic encephalitis (PNLE) affects limbic portions of the brain associated with recognition of social signals of emotions. Yet it is not known whether this perceptual ability is impaired in individuals with PNLE. We therefore conducted a single case study to explore possible impairments in recognising facially, vocally, and bodily expressed emotions, using standardised emotion recognition tests. Facial expression recognition was tested with two forced-choice emotion-labelling tasks using static faces with either prototypical or morphed blends of basic emotions. Recognition of vocally and bodily expressed emotions was also tested with forced-choice labelling tasks, one based on prosodic cues, the other on whole-body movement cues. We found a deficit in fear and disgust recognition from both face and voice, while recognition of bodily expressed emotions was unaffected. These findings are consistent with data from previous studies demonstrating critical roles for certain brain regions – particularly the amygdala and insular cortex – in processing facially and vocally displayed basic emotions, and furthermore, suggest that recognition of bodily expressed emotions may not depend on neural structures involved in facial and vocal emotion recognition. Impaired facial and vocal emotion recognition may form a further neuropsychological marker of limbic encephalitis, in addition to the already well-described mnemonic deficits.

1. INTRODUCTION

Paraneoplastic limbic encephalitis (PNLE) (Brierley et al., 1960) is a rare condition, in which antibodies produced to target tumor cells destroy the limbic portions of the central nervous system (Gultekin et al., 2000). In the majority of cases, mesiotemporal regions, but also the basal ganglia and insular cortex are affected (Vollmer et al., 1993). Clinical symptoms vary and may include psychiatric abnormalities (affective changes, hallucinations), personality changes, and cognitive deficits ranging from confusional states to more circumscribed deficits such as dyscalculia, apraxia and aphasia (Gultekin et al., 2000).

Neuropsychiatric descriptions have focussed mainly on memory deficits as the most salient neuropsychological marker of PNLE (Bak et al., 2001). However, neuropsychological research has shown that lesions to the amygdala can result in deficits in recognising facial and vocal expressions of fear, and that lesions to insular cortex and basal ganglia can result in deficits in recognising facial and vocal expressions of disgust (Calder et al., 2001). Since these regions are prominently affected in PNLE, deficits in emotion recognition should be evident in this disorder. Surprisingly, until now, there has been no study looking in more detail at emotion processing in PNLE. The current study therefore aimed to investigate the presence of recognition deficits for facially and vocally displayed basic emotions in limbic encephalitis using well-established and standardised neuropsychological procedures.

While lesions to the amygdala can impair recognition of facially and vocally expressed fear, there is some evidence that these lesions are not associated with impaired recognition of dynamic displays of bodily expressed fear (Atkinson et al., 2007a). It is not yet known whether an impaired ability to recognise facially and vocally displayed disgust is associated with impaired recognition of bodily expressions of disgust. A supplementary

aim of the current study was, therefore, to examine the ability of our PNLE patient to recognise bodily expressed emotions.

2. CASE REPORT

2.1. Clinical presentation and history

Case H.N. is a 40-year-old university educated male who was admitted to hospital in 2002 after suffering from a grand mal seizure. An initial contrast enhanced MRI revealed abnormalities in the mesiotemporal region of the right hemisphere suggesting a possible tumour. However, stereotactic biopsy revealed inflammatory changes in this region. This finding was supported by CSF pleocytosis with 9 cells per μl . CSF analysis further showed positive oligoclonal bands as an indicator of intrathecally synthesised IgG antibodies. Following up this line of evidence, anti-MA2 antibodies were found, leading to the definite diagnosis of paraneoplastic limbic encephalitis. Congruent with this diagnosis, H.N. reported being suspicious since 2001 of having a testicular cancer, however, close examination showed no evidence of a neoplasm but a palpable concretion in one testicle, possibly indicating the site of a former tumour successfully targeted by MA2-antibodies. Glucocorticoid treatment started immediately after diagnosis of PNLE in 2002 (5 x 500 mg methylprednisolone every six weeks) for up to two years. After 2 years of treatment, steroids were discontinued in 2004 because of osteoporosis and replaced by repetitive high dose intravenous immunoglobulins (3 x 30 g every six weeks). In addition, H.N. continues to be administered varying doses of anti-convulsive medication, as he suffered from up to 30 simple partial seizures per day, characterised by aureatic experiences of anxiety, uneasiness, and sensations of smelling chemical substances.

MRI scans were performed between 2002 and the time of testing (2006), routinely at intervals of approximately 6 months. Follow-up MRI scans from 2002 to 2004 revealed progressive atrophic changes to the right mesiotemporal/amygdalar region and insula.

Since 2004, however, the condition was stable and unchanged. Figure 1 (taken at time of neuropsychological assessment) illustrates the affected regions.

Figure 1 about here, please

Structural alterations were accompanied by personality changes. During the course of the disease, mild obsessive-compulsive behaviour emerged. For example, H.N. fastidiously keeps notes on virtually all matters of his disease, which, at the time of testing, filled three lever arch files. When discussing matters with doctors, H.N. always has these files at hand and refers to them. New questions he intends to raise are kept in a separate loose-leaf folder.

2.2. Neuropsychology

H.N. gave written informed consent for this investigation, which had been approved by the local ethics committee of the Medical Faculty of Heidelberg University, in accordance with the Declaration of Helsinki.

2.2.1. Background Testing

At time of testing in spring 2006, H.N. was well oriented to time and location. The German version of the HADS (Hospital Anxiety and Depression Scale) revealed scores in the normal range with 7 points for anxiety and 7 points for depression (cut-off is 11). A short neuropsychological battery was administered examining frontal lobe functioning (*Trail Making Test, Lexical and Semantic Word Fluency*), construction (*Rey-Osterrieth Figure, copying*), visuo-motor function (*Digit-Symbol Test*), visual memory (*Rey-Osterrieth Figure, delayed reproduction*), and verbal memory (*Digit Span forward and backward, German version of the CVLT*). In the German version of the CVLT memory test, participants are

asked to remember a list of 15 words presented five times. This is followed by a distracter list. The first list then has to be reproduced. Thirty minutes later, the participants are again asked to reproduce the first list. The results of these neuropsychological tests are given in Table 1. Results show pronounced deficits in verbal memory functions.

Table 1 about here, please

2.2.2. Recognition of facial expressions of emotion

To assess the ability to recognise facial expressions of basic emotions, two separate tests taken from the *Facial Expressions of Emotion: Stimuli and Tests* (FEEST) were used (Young et al., 2002).

Ekman 60 Faces test - The Ekman 60 Faces test contains photographs of the faces of 10 people from the Ekman and Friesen series (Ekman and Friesen, 1976). For each face, there are poses corresponding to each of six basic emotions (happiness, surprise, fear, sadness, disgust, and anger), giving a total of 60 photographs (10 for each emotion), which are presented in random order. The maximum score is 10 for each of the 6 emotion categories.

Emotion Hexagon - The Emotion Hexagon test uses photographic-quality continua of morphed images of an individual's face from the Ekman and Friesen series (poser JJ), which were prepared by blending between prototype expressions. The test set consists in 30 stimuli, comprising 5 morphed images for each of 6 emotion continua: happiness – surprise, surprise – fear, fear – sadness, sadness – disgust, disgust – anger, and anger – happiness, in proportions 90/10 (e.g., 90% fear + 10% surprise), 70/30 (70% fear + 30%

surprise), 50/50 (50% fear + 50% surprise), 30/70 (30% fear + 70% surprise), and 10/90 (10% fear + 70% surprise). The test involves a practice block of 30 trials, followed by 5 test blocks. In each block of trials the 30 images are presented once each, in random order. For the purposes of scoring, the responses to the 50/50 morphed images (which are not usually identified consistently as one particular emotion) and the responses to the practice block trials are excluded, leaving a maximum score of 20 for each of the emotion categories (i.e., the 4 images most similar to each specific emotional expression, repeated across 5 blocks of test trials).

Procedures - For both the Ekman 60 and Emotion Hexagon tests, the faces are presented one at a time for 5 seconds each, and the participant is asked to decide which of the emotion names (happiness, sadness, surprise, disgust, anger, and fear) best describes the facial expression shown. The names of these six emotions are visible on the computer screen throughout the test, with the order in which the emotion names are shown on the screen randomised each time the test is given. Full details of the procedure for each test can be found in the manual accompanying the FEEST (Young et al., 2002).

Results - Performance of H.N. was compared with the cut-off scores derived from the tests' standardisation samples. Significant impairments for recognition of disgust and fear were found for both the Ekman 60 and the Emotion Hexagon tests. The results are summarised in Table 2. Table 3 provides the full matrix of H.N.'s responses for the Ekman 60 test. As can be seen from Table 3, H.N. misclassified 4 out of 5 disgust expressions in the Ekman 60 test as angry, and the fifth he labelled as surprised. Disgust and anger are normally fairly commonly confused facial expressions (Ekman & Friesen, 1976). He misclassified all 10 fearful expressions, 3 of which were labelled as surprised, 2 as sad, 2 as angry, 2 as disgusted, and 1 as happy. Normally, common misclassifications for fearful

expressions are surprised and sad, but rarely angry or happy (Ekman & Friesen, 1976).

Interestingly, H.N. did not use the label 'fear' at all in the Ekman 60 test, although he did in the Emotion Hexagon test.

Tables 2 and 3 about here, please

Figure 2 about here, please

Figure 2 shows responses of H.N. on the Emotion Hexagon test. The patient's performance is contrasted for illustration purposes with the performance of a subset of 96 participants forming part of the standardisation sample of the FEEST. H.N. misclassified 6 out of the 20 disgust expressions presented as angry, and 7 expressions as sad. Two expressions were misclassified as fear and 1 expression as surprise. Disgust is often confused in healthy participants with facial expression of anger and sadness (Ekman & Friesen, 1976). He misclassified 12 out of 20 fearful expressions, 4 of which were labelled as surprised, 5 as disgusted, and 3 as angry. Normally, common misclassifications for fearful expressions are surprised and sad, but rarely disgusted or angry (Ekman & Friesen, 1976).

2.2.3. Recognition of vocal expressions of emotion

Test and procedures - Recognition of vocally presented emotions was assessed using the Morgenstern test (Sprengelmeyer et al., 1996). Meaningless words were used to create a set of 10 different nonsense "sentences", each spoken by an actor with a happy, surprised, fearful, sad, disgusted, or angry vocal intonation. This gives a total of 60 stimuli with a possible maximum of 10 for each of the six emotions. Stimuli were presented in

pseudo-random order. As in the facial expression task, participants had to decide which of the 6 basic emotion labels best described the vocal intonation.

H.N.'s recognition rates were compared with the performance of an age-matched (mean age: 41.7 years, SD 7.2) and education-matched (mean years of education: 15.8 years, SD 2.9) control group (n = 30).

Results - As for the facial expression tests, significant deficits for recognition of fear and disgust were found, as summarised in Table 2. As can be seen from Table 4, common confusions for H.N. on this test were labelling fearful expressions as sad (4 out of 10 expressions) and disgusted expressions as angry (6 out of 10 expressions). Mistaking fearful for sad vocal expressions is a common confusion across cultures, including in Germany (Scherer et al., 2001); however, on this Morgenstern test it tends to be no more common than labelling fearful vocal expressions as disgusted, which H.N. did not do. Mistaking disgusted for angry expressions on this test is not as common as mistaking them for surprise, which again H.N. did not do.

Tables 4 and 5 about here, please

2.2.4. Recognition of bodily expressions of emotion

Test and procedures - Finally, we examined recognition of bodily expressed emotions. Ten actors (5 male) with thirteen 20mm-wide reflective strips attached to head and major joints of the body were asked to produce movements expressing 5 basic emotions: happiness, fear, sadness, disgust, or anger. This resulted in a total of fifty video clips with a length between 4.5 and 9 seconds and with 10 clips for each emotion. When presented, only the reflective strips are visible as moving patches against a black background (Atkinson et al., 2004). Similar to the other recognition tasks, participants had to decide

which emotion best described each display by choosing the appropriate emotion label from a list of 5 (anger, disgust, fear, happiness, sadness).

Results - When compared to an age- and education-matched control group, H.N. showed no impairments on this task, as summarised in Table 2. Furthermore, his classification errors (see Table 5) were the same as those typically made by neurologically healthy individuals, such as occasionally classifying fearful body movements as disgusted, disgusted movements as sad, and certain happy movements as angry (Atkinson et al., 2004; Atkinson et al., 2007b).

3. DISCUSSION

We investigated various aspects of emotion recognition in a person suffering from limbic encephalitis and found significant deficits in recognising facial and vocal expressions of disgust and fear. Given that case H.N. showed atrophic changes extending from mesiotemporal regions to the insular cortex, principally in the right hemisphere, these findings did not come as a surprise because previous neuropsychological research on people with damage to the amygdala has shown selective deficits in recognising fearful facial and vocal expressions, while dysfunction of the insular cortex has been shown to impair recognition of disgust from both face and voice (reviewed by Calder et al., 2001). The importance of these neural structures for emotion recognition has been further highlighted by numerous functional imaging studies showing activation to faces expressing fear and disgust (for reviews, see Phan et al., 2002; Calder et al., 2001; Murphy et al., 2003). In what follows, we discuss several aspects of H.N.'s emotion recognition performance in relation to these previous findings and the specific locations of his lesions. We finish with a comment about the possible clinical implications of emotion recognition deficits in PNLE.

The right lateralised damage to H.N.'s brain and his deficit in facial and vocal

emotion recognition is partly consistent with previous lesion evidence for the right hemisphere's critical role in the perception and recognition of emotional prosody and facial expressions (e.g., Heilman et al., 1984; Blonder et al., 1991; Kucharska-Pietura et al., 2003; Adolphs et al., 2000; Borod et al., 1998), as well as with functional imaging evidence of right hemisphere dominance in processing emotional (relative to emotionally neutral) facial expressions (e.g., Lane et al., 1995) and prosody (e.g., Mitchell et al., 2003; Bach et al., 2008). Yet much of this evidence implicates right-hemisphere cortical regions that remain spared in H.N. and damage to which tends to result in a more global deficit in facial emotion recognition than that we observed with H.N. While damage to subcortical structures can impair the recognition of facially and vocally expressed emotions without evident lateralization (Yip et al., 2004), there is some evidence of lateralization from cases of more focal lesions to those (subcortical and cortical) structures which are affected in H.N. Unilateral or asymmetric amygdala damage tends to result in milder and more variable impairments in facial and vocal emotion recognition than bilateral damage (Adolphs et al., 2001; Anderson et al., 2000; Fowler et al., 2006); nonetheless, some of this evidence indicates a more critical role for the right than the left amygdala and surrounding medial temporal cortex in the recognition of facial expressions of fear (Adolphs et al., 2001) or of withdrawal-related emotions more generally (Anderson et al., 2000).

Two case studies have shown clear evidence of insula and basal ganglia damage selectively impairing the recognition of facial and vocal expressions of disgust; in one, the patient's lesion was in the left hemisphere (Calder et al., 2000), while in the other the lesion was bilateral with extensive temporal lobe damage (Adolphs et al., 2003). Neuroimaging evidence implicates right as well as left insula and basal ganglia involvement in the perception of facial and vocal expressions of disgust (e.g.,

1 lesion evidence for the critical involvement of right insula – in addition to right
2
3 somatosensory cortex, the latter spared in H.N. – in the explicit recognition of facial
4
5 (Adolphs et al., 2000) and vocal expressions (Adolphs et al., 2002) of emotions in general,
6
7 rather than disgust specifically.
8
9

10 In addition to facial and vocal expressions, we used dynamic point-light displays of
11
12 bodily expressions (Atkinson et al., 2004) to assess recognition of basic emotions.
13
14 Interestingly, we found no difference in performance between H.N. and the control group
15
16 on this rather difficult task. Why might this be? It is instructive to compare and contrast our
17
18 results with previously published findings of individuals with damage either to the
19
20 amygdala or to basal ganglia and insula.
21
22
23
24

25 The results of the present study are consistent with the recent finding of one person
26
27 with selective bilateral amygdala lesions, who is known to be severely impaired at
28
29 recognising fear from faces, but who was not impaired in recognising fear from either body
30
31 movements or static postures (Atkinson et al., 2007a). It should be noted that the body
32
33 movement stimuli in that study were drawn from the same set as that used in the present
34
35 study.
36
37
38
39

40 Contradicting results, however, come from the only other single case study to have
41
42 examined the effect of amygdala lesions on emotion recognition in which static body
43
44 expressions have been used (Sprengelmeyer et al., 1999). For this male patient with a
45
46 bilateral amygdala lesion, a selective impairment in identifying fear from static body
47
48 postures, as well as from faces and voices, was reported. However, this subject's lesion
49
50 included some damage to the left thalamus, and thus it is possible that the impaired
51
52 recognition of fear from static body postures in this subject was a consequence of damage
53
54 to the thalamus or both the thalamus and amygdala. In this regard it is pertinent to note
55
56 evidence indicating a causal role for the pulvinar (especially its medial aspect) in the
57
58
59
60
61
62
63
64
65

perception and recognition of fear, at least from faces. Most relevantly, a patient with complete unilateral loss of the pulvinar was incapable of recognising briefly presented fearful facial expressions in his contralateral field, yet three other patients, with damage limited to anterior and lateral pulvinar, showed no deficits in facial fear recognition (Ward et al., 2007). It is yet to be established whether pulvinar damage similarly impairs fear recognition from vocal expressions or from static or dynamic bodily expressions. Furthermore, it is as yet unclear why damage to the amygdala that spares the thalamus/pulvinar tends to impair the recognition of emotions, especially fear, from faces (and in some cases voices) but not bodies, whereas damage to both the amygdala and the thalamus/pulvinar might impair the recognition of emotions, especially fear, from all three stimulus types. Further research is necessary to investigate these dissociations.

As already mentioned, 2 single cases have been described with selective impairment in the recognition of facial and vocal expressions of disgust following insula and basal ganglia damage. In one of these cases, the damage was confined to the left insula and basal ganglia (Calder et al., 2000), whereas in the other case the damage was bilateral and extended to the temporal lobes (Adolphs et al., 2003); interestingly, in this latter case, the selectivity of the disgust recognition deficit was evident for dynamic but not static facial expressions (the patient was impaired in recognising all basic emotions other than happiness from static faces). Pre-symptomatic individuals with Huntington's disease, in whom atrophic changes to the insular cortex are reported (Thieben et al., 2002), also display a disproportionate deficit in recognition of facial expressions of disgust (Sprengelmeyer et al., 2006). With progression of the disease and the involvement of other neural substrates, recognition of other basic emotions from faces and voices becomes increasingly affected (e.g., Sprengelmeyer et al., 1996; Sprengelmeyer et al., 1997). Despite some questions over the specificity of the impairment for the recognition of disgust (Milders et al., 2003; Henley et al., 2008), there is evidence that individuals with

Huntington's disease are impaired not only in recognising facially and vocally expressed disgust, but also in classifying disgusting pictures, in responding to disgusting odorants, and in providing declarative knowledge about the situational determinants of disgust (Hayes et al., 2007). Another pathological condition, in which recognition of facial expressions of disgust has been reported, is Obsessive Compulsive Disorder (Sprengelmeyer et al., 1997). It is worth mentioning that H.N. also developed a mild form of obsessive-compulsive behaviour as a consequence of his limbic encephalitis. The relationship between symptoms of OCD and impaired disgust recognition merits further investigation.

To date, no study examining the recognition of bodily expressed disgust has been conducted in people with lesions to the insular cortex, and there is only one published study having examined the recognition of emotions from bodily expressions in individuals with Huntington's disease; however, even in this study the recognition of disgusted postures was not tested. De Gelder et al. (2008) reported impaired recognition of anger from static body postures in a Huntington's disease group, as well as impaired recognition of emotionally neutral instrumental actions from static images of whole body postures, but not of sad or fearful postures. Given the widespread deficits in disgust processing in people with pathological changes to the insula and basal ganglia, we would not have been surprised if it had turned out that H.N. was impaired in recognising disgust in body expressions. There are several possible reasons why this prediction was not borne out, all of which deserve investigation.

The first reason why H.N. was not impaired on our bodily emotion recognition task, despite being impaired at recognising disgust and fear in faces and voices, might be to do with differences in the nature of the emotion recognition tasks between studies. In particular, whereas H.N. performed a forced-choice emotion-labelling task, the Huntington's disease individuals in de Gelder et al.'s (2008) study engaged in a task

1 requiring them to match one of two body postures with a simultaneously presented target
2 posture. However, in the light of H.N.'s neuropsychological profile, it would be reasonable
3 to assume that H.N. would be more likely to be impaired on a forced-choice labelling task
4 than on a task requiring matching of simultaneously presented images of postures. A
5 second reason might be to do with differences in stimuli between our tasks and between
6 studies. In the current study, bodily emotion recognition was tested with moving stimuli,
7 whereas the facial emotion recognition task involved static stimuli. Moreover, whereas
8 H.N. classified emotions in point-light body movement stimuli, in which static body form
9 cues are minimal but motion cues preserved, the Huntington's disease individuals in de
10 Gelder et al.'s (2008) study were presented with static body postures. It is unlikely that a
11 general advantage for dynamic over static stimuli would adequately account for H.N.'s
12 spared performance on the bodily expression task despite impaired performance on the
13 facial expression task, for the emotions expressed in the vocal stimuli also arguably evolve
14 over time and yet he was impaired in recognising disgust and fear on this task as well.
15 Nonetheless, it is possible that the specifically visual motion cues aided H.N. on the bodily
16 expression task.

17
18 Finally, we turn to a brief consideration of the patterns of errors in H.N.'s emotion
19 recognition performance. These patterns of errors were similar to those from neurologically
20 healthy individuals except for facial and vocal expression of fear and disgust.

21
22 For fear, H.N. labelled in the Ekman 60 test 20% of fearful expressions as angry,
23 20% as disgusted, and 10% as happy; in the Emotion Hexagon test he labelled 25% of
24 fearful expressions as disgusted and 15% as angry. This pattern of errors is qualitatively
25 and quantitatively distinct from healthy participants. Only quantitatively distinct from the
26 performance of healthy participants is H.N.'s pattern of errors for facial expressions of
27 disgust, which is most often confused with anger and sadness. The reason for this
28 distinction is yet unclear and has to be explored. However, a possible explanation is the

extent of neurological damage, which is more extensive to the amygdala than to the insular cortex. In the vocal expression test he labelled 60% of disgusted stimuli as angry. Such errors are very rarely normally seen, underlining the severity of H.N.'s impairment in recognising fear in faces and disgust in voices.

In conclusion, the deficits in emotion recognition in case H.N. make it worthwhile to look more closely at this kind of impairment in a larger group of people suffering from antibody associated paraneoplastic limbic encephalitis. It may well be that impaired emotion processing forms a core symptom of this disorder in addition to the well described memory deficits (Vollmer et al., 1993). However, additional studies are necessary to support this claim. Our findings therefore could have some clinical implications. If deficits in emotion recognition turn out to be symptomatic for PNLE, we suggest that possible deficits in emotion recognition should be assessed routinely for optimal social adjustment of these patients.

REFERENCES

- ADOLPHS R, DAMASIO H, and TRANEL D. Neural systems for recognition of emotional prosody: A 3-d lesion study. *Emotion*, 2: 23-51., 2002.
- ADOLPHS R, DAMASIO H, TRANEL D, COOPER G, and DAMASIO AR. A role for somatosensory cortices in the visual recognition of emotion as revealed by three-dimensional lesion mapping. *Journal of Neuroscience*, 20: 2683-90, 2000.
- ADOLPHS R, TRANEL D, and DAMASIO AR. Dissociable neural systems for recognizing emotions. *Brain and Cognition*, 52: 61-9., 2003.
- ADOLPHS R, TRANEL D, and DAMASIO H. Emotion recognition from faces and prosody following temporal lobectomy. *Neuropsychology*, 15: 396-404., 2001.

- ANDERSON AK, SPENCER DD, FULBRIGHT RK, and PHELPS EA. Contribution of the anteromedial temporal lobes to the evaluation of facial emotion. *Neuropsychology*, 14: 526-36., 2000.
- ATKINSON AP, DITTRICH WH, GEMMELL AJ, and YOUNG AW. Emotion perception from dynamic and static body expressions in point-light and full-light displays. *Perception*, 33: 717-746, 2004.
- ATKINSON AP, HEBERLEIN AS, and ADOLPHS R. Spared ability to recognise fear from static and moving whole-body cues following bilateral amygdala damage. *Neuropsychologia*, 45: 2772-2782, 2007a.
- ATKINSON AP, TUNSTALL ML, and DITTRICH WH. Evidence for distinct contributions of form and motion information to the recognition of emotions from body gestures. *Cognition*, 104: 59-72, 2007b.
- BACH DR, GRANDJEAN D, SANDER D, HERDENER M, STRIK WK, and SEIFRITZ E. The effect of appraisal level on processing of emotional prosody in meaningless speech. *Neuroimage*, 42: 919-927, 2008.
- BAK TH, ANTOUN N, BALAN KK, and HODGES JR. Memory lost, memory regained: Neuropsychological findings and neuroimaging in two cases of paraneoplastic limbic encephalitis with radically different outcomes. *Journal of Neurology Neurosurgery and Psychiatry*, 71: 40-47, 2001.
- BLONDER LX, BOWERS D, and HEILMAN KM. The role of the right hemisphere in emotional communication. *Brain*, 114 (Pt 3): 1115-27, 1991.
- BOROD JC, CICERO BA, OBLER LK, WELKOWITZ J, ERHAN HM, SANTACHI C, GRUNWALD IS, AGOSTI RM, and WHALEN JR. Right hemisphere emotional perception: Evidence across multiple channels. *Neuropsychology*, 12: 446-58, 1998.
- BRIERLEY JB, CORSELLIS JAN, HIERONS R, and NEVIN S. Subacute encephalitis of later adult life. Mainly affecting the limbic areas. *Brain*, 83: 357, 1960.
- CALDER AJ, KEANE J, MANES F, ANTOUN N, and YOUNG AW. Impaired recognition and experience of disgust following brain injury. *Nature Neuroscience*, 3: 1077-1078, 2000.

- CALDER AJ, LAWRENCE AD, and YOUNG AW. Neuropsychology of fear and loathing. *Nature Reviews Neuroscience*, 2: 352-363, 2001.
- DE GELDER B, VAN DEN STOCK J, BALAGUER RDD, and BACHOUD-LEVI A-C. Huntington's disease impairs recognition of angry and instrumental body language. *Neuropsychologia*, 46: 369-373, 2008.
- EKMAN P and FRIESEN WV. *Pictures of facial affect*. Palo Alto, CA: Consulting Psychologist's Press, 1976.
- FOWLER HL, BAKER GA, TIPPLES J, HARE DJ, KELLER S, CHADWICK DW, and YOUNG AW. Recognition of emotion with temporal lobe epilepsy and asymmetrical amygdala damage. *Epilepsy & Behavior*, 9: 164-172, 2006.
- GULTEKIN SH, ROSENFELD MR, VOLTZ R, EICHEN J, POSNER JB, and DALMAU J. Paraneoplastic limbic encephalitis: Neurological symptoms, immunological findings and tumour association in 50 patients. *Brain*, 123: 1481-1494, 2000.
- HAYES CJ, STEVENSON RJ, and COLTHEART M. Disgust and Huntington's disease. *Neuropsychologia*, 45: 1135-1151, 2007.
- HEILMAN KM, BOWERS D, SPEEDIE L, and COSLETT HB. Comprehension of affective and nonaffective prosody. *Neurology*, 34: 917-21, 1984.
- HENLEY SMD, WILD EJ, HOBBS NZ, WARREN JD, FROST C, SCAHILL RI, RIDGWAY GR, MACMANUS DG, BARKER RA, FOX NC, and TABRIZI SJ. Defective emotion recognition in early hd is neuropsychologically and anatomically generic. *Neuropsychologia*, 46: 2152-2160, 2008.
- KUCHARSKA-PIETURA K, PHILLIPS ML, GERNAND W, and DAVID AS. Perception of emotions from faces and voices following unilateral brain damage. *Neuropsychologia*, 41: 1082-90., 2003.
- LANE RD, KIVLEY LS, DU BOIS MA, SHAMASUNDARA P, and SCHWARTZ GE. Levels of emotional awareness and the degree of right hemispheric dominance in the perception of facial emotion. *Neuropsychologia*, 33: 525-38., 1995.
- MILDERS M, CRAWFORD JR, LAMB A, and SIMPSON SA. Differential deficits in expression

recognition in gene-carriers and patients with Huntington's disease. *Neuropsychologia*, 41: 1484-92., 2003.

MITCHELL RL, ELLIOTT R, BARRY M, CRUTTENDEN A, and WOODRUFF PW. The neural response to emotional prosody, as revealed by functional magnetic resonance imaging. *Neuropsychologia*, 41: 1410-21., 2003.

MURPHY FC, NIMMO-SMITH I, and LAWRENCE AD. Functional neuroanatomy of emotions: A meta-analysis. *Cognitive, Affective and Behavioral Neuroscience*, 3: 207-33., 2003.

PHAN KL, WAGER T, TAYLOR SF, and LIBERZON I. Functional neuroanatomy of emotion: A meta-analysis of emotion activation studies in pet and fmri. *Neuroimage*, 16: 331-48., 2002.

PHILLIPS ML, YOUNG AW, SCOTT SK, CALDER AJ, ANDREW C, GIAMPIETRO V, WILLIAMS SC, BULLMORE ET, BRAMMER M, and GRAY JA. Neural responses to facial and vocal expressions of fear and disgust. *Proceedings of the Royal Society of London. Series B: Biological Sciences*, 265: 1809-17, 1998.

PHILLIPS ML, YOUNG AW, SENIOR C, BRAMMER M, ANDREW C, CALDER AJ, BULLMORE ET, PERRETT DI, ROWLAND D, WILLIAMS SC, GRAY JA, and DAVID AS. A specific neural substrate for perceiving facial expressions of disgust. *Nature*, 389: 495-8, 1997.

SCHERER KR, BANSE R, and WALLBOTT HG. Emotion inferences from vocal expression correlate across languages and cultures. *Journal of Cross Cultural Psychology*, 32: 76-92, 2001.

SPRENGELMEYER R, RAUSCH M, EYSEL UT, and PRZUNTEK H. Neural structures associated with recognition of facial expressions of basic emotions. *Proceedings of the Royal Society of London, B, Biological Sciences*, 265: 1927-31., 1998.

SPRENGELMEYER R, SCHROEDER U, YOUNG AW, and EPPLEN J. Disgust in pre-clinical Huntington's disease: A longitudinal study . *Neuropsychologia*, 44: 518-533, 2006.

SPRENGELMEYER R, YOUNG AW, CALDER AJ, KARNAT A, LANGE H, HOMBERG V, PERRETT DI, and ROWLAND D. Loss of disgust: Perception of faces and emotions in Huntington's disease. *Brain*, 119 (Pt 5): 1647-65, 1996.

SPRENGELMEYER R, YOUNG, AW, PUNDT I, SPRENGELMEYER A, CALDER AJ, BERRIOS G, WINKEL R,
VOLLMÖLLER W, KUHN W, SARTORY G, and PRZUNTEK H. Disgust implicated in obsessive-
compulsive disorder. *Proceedings of the Royal Society of London: Biological Sciences*,
264: 1767-1773, 1997.

SPRENGELMEYER R, YOUNG AW, SCHROEDER U, GROSSENBACHER PG, FEDERLEIN J, BUTTNER T,
and PRZUNTEK H. Knowing no fear. *Proceedings of the Royal Society of London. Series B:*
Biological Sciences, 266: 2451-6, 1999.

SPRENGELMEYER R, YOUNG AW, SPRENGELMEYER A, CALDER AJ, ROWLAND D, PERRETT DI,
HÖMBURG V, and LANGE H. Recognition of facial expressions: Selective impairment of
specific emotions in Huntington's disease. *Cognitive Neuropsychology*, 14: 839-879, 1997.

THIEBEN MJ, DUGGINS AJ, GOOD CD, GOMES L, MAHANT N, RICHARDS F, MCCUSKER E, and
FRACKOWIAK RS. The distribution of structural neuropathology in pre-clinical Huntington's
disease. *Brain*, 125: 1815-28, 2002.

VOLLMER J, FERBERT A, and THRON A. Paraneoplastic limbic encephalitis: A case report.
Nervenarzt, 64: 659-662, 1993.

WARD R, CALDER AJ, PARKER M, and AREND I. Emotion recognition following human pulvinar
damage. *Neuropsychologia*, 45: 1973-1978, 2007.

YIP JT, LEUNG KK, LI LS, and LEE TM. The role of sub-cortical brain structures in emotion
recognition. *Brain Injury*, 18: 1209-17, 2004.

YOUNG AW, PERRETT DI, CALDER AJ, SPRENGELMEYER R, and EKMAN P. *Facial expressions of
emotion: Stimuli and tests (FEEST)*. Bury St. Edmunds: Thames Valley Test Company,
2002.

Table 1: Results of neuropsychological background tests.

Neuropsychological Background Testing

	Score	Percentile
Frontal lobe functioning		
Trails A (performance in sec.)	36 sec	30-40
Trails B (performance in sec.)	71 sec	30-40
Word Fluency (No. of Letter starting with S; 1 min)	13	15-20
Word Fluency (No. of Animals; 1 min)	29	5-10
Construction		
Rey-Osterrieth Figure (copying, max. 36 points)	34	70-75
Visuo-motor function		
Digit-Symbol Test	33	5-10
Visual Memory		
Rey-Osterrieth Figure (delayed reproduction, max. 36 points)	6	5-10
Verbal Memory		
Digit Span		
Forward	4	0-5
Backwards	3	0-5
CVLT		
Total no. of remembered words (immediately)	52/75	45-55
Reproduction after interference	5/15	0-5
Delayed recall	5/15	0-5
Delayed Recognition	13/15	15-30

Table 2: Results of tests for assessing emotion recognition.

Recognition of facial, vocal and postural expressions of emotion

	Ekman 60 Faces H.N.	Emotion Hexagon H.N.
Surprise	7	15
Happiness	10	17
Fear	0 *	8 *
Sadness	7	13
Disgust	5 *	6 *
Anger	10	16

(* = performance below the test's cut-off score)

	Morgenstern test				Emotional Postures			
	H.N.	Controls	z-score		H.N.	Controls	z-score	
		Mean	SD			Mean	SD	
Surprise	9	8.27	1.17	-0.62				
Happiness	5	6.40	1.69	0.82	6	7.73	1.57	1.11
Fear	3	7.57	1.65	2.77 **	6	7.57	1.45	1.08
Sadness	6	8.57	1.50	1.71	6	7.97	1.25	1.58
Disgust	0	6.87	1.91	3.60 ***	6	6.37	1.97	0.19
Anger	8	9.17	1.05	1.11	5	7.57	1.79	1.44

Scores marked with asterisks are significantly lower than those of the control group:

* $p < .05$, ** $p < .01$, *** $p < .001$.

Table 3. The full response matrix for patient H.N. on the Ekman 60 facial emotion recognition test. The figures represent the number of times a particular response label (columns) was chosen for each of the represented facial emotion categories (rows). Figures in bold are for correct responses.

Stimulus	Seen as					
	happiness	surprise	fear	sadness	disgust	anger
happiness	10	0	0	0	0	0
surprise	1	7	0	0	0	2
fear	1	3	0	2	2	2
sadness	0	0	0	7	2	1
disgust	0	1	0	0	5	4
anger	0	0	0	0	0	10

Table 4. The full response matrix for patient H.N. on the Morgenstern vocal emotion recognition task. The figures represent the number of times a particular response label (columns) was chosen for each of the represented vocal emotion categories (rows). Figures in bold are for correct responses. We included a column labeled ‘nothing’, since for three stimuli H.N. refused to label the emotional expression, stating that he did not hear any emotion in the voice.

Stimulus	Heard as						
	happiness	surprise	fear	sadness	disgust	anger	nothing
happiness	5	3	0	1	0	1	0
surprise	0	9	0	1	0	0	0
fear	0	2	3	4	0	1	0
sadness	0	2	2	6	0	0	1
disgust	1	0	0	0	0	6	3
anger	0	2	0	0	0	8	0

Table 5. The full response matrix for patient H.N. for the body movement emotion

recognition test. The figures represent the number of times a particular response label (columns) was chosen for each of the represented facial emotion categories (rows).

Figures in bold are for correct responses. We included a column labeled ‘nothing’, since for four stimuli H.N. refused to label the emotional expression, stating that he did not see any emotion in the given displays.

Stimulus	Seen as					
	happiness	fear	sadness	disgust	anger	nothing
happiness	6	0	0	0	3	1
fear	0	6	1	2	1	0
sadness	0	3	6	0	0	0
disgust	0	1	2	5	1	1
anger	1	0	0	1	6	2

Figure Legends

Figure 1: Horizontal MRI scans (FLAIR sequence) showing pathological signal enhancements in the right insular cortex (1), the right temporal operculum (2), and the posterior part of the parahippocampal region (3). There are further signal enhancements in the temporal uncus (4), the temporal pole (6), and the more ventral regions of the right temporal lobe (7). MRI scans d to f show severe atrophic changes to the right amygdala (5).

Figure 2: Identification of the morphed facial emotion images of the Emotion Hexagon test by H.N. and control subjects. Along the horizontal axis HA, SU, FE, SA, DI and AN represent happiness, surprise, fear, sadness, disgust and anger respectively and 1, 3, 5, 7 and 9 represent 10, 30, 50, 70, and 90% respectively. Thus HA9-SU1 is a morphed image of 90% happiness and 10% surprise.

Figure 1

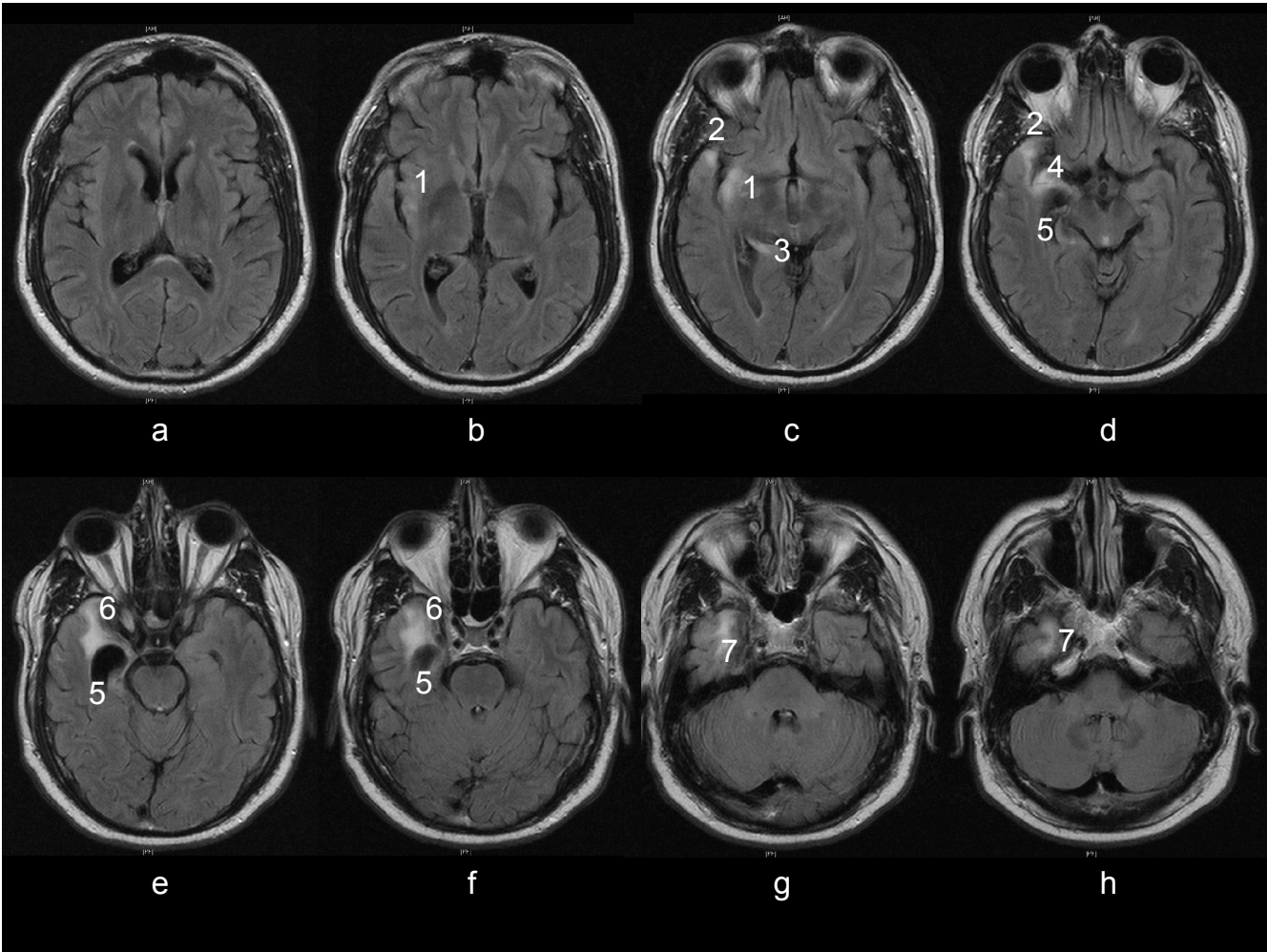

Figure 2

