

Durham Research Online

Deposited in DRO:

09 April 2018

Version of attached file:

Published Version

Peer-review status of attached file:

Peer-reviewed

Citation for published item:

Maruthappu, Thiviyan and McGinty, Lisa A. and Blaydon, Diana C. and Fell, Benjamin and Määttä, Arto and Duit, Rebecca and Hawkins, Tim and Braun, Kristin M. and Simpson, Michael A. and O'Toole, Edel A. and Kelsell, David P. (2018) 'Recessive mutation in FAM83G associated with palmoplantar keratoderma and exuberant scalp hair.', *Journal of investigative dermatology.*, 138 (4). pp. 984-987.

Further information on publisher's website:

<https://doi.org/10.1016/j.jid.2017.10.031>

Publisher's copyright statement:

© 2017 The Authors. Published by Elsevier, Inc. on behalf of the Society for Investigative Dermatology. This is an open access article under the CC BY license (<http://creativecommons.org/licenses/by/4.0/>).

Additional information:

Use policy

The full-text may be used and/or reproduced, and given to third parties in any format or medium, without prior permission or charge, for personal research or study, educational, or not-for-profit purposes provided that:

- a full bibliographic reference is made to the original source
- a [link](#) is made to the metadata record in DRO
- the full-text is not changed in any way

The full-text must not be sold in any format or medium without the formal permission of the copyright holders.

Please consult the [full DRO policy](#) for further details.

Recessive Mutation in *FAM83G* Associated with Palmoplantar Keratoderma and Exuberant Scalp Hair

Journal of Investigative Dermatology (2018) 138, 984–987; doi:10.1016/j.jid.2017.10.031

TO THE EDITOR

Palmoplantar keratodermas are a heterogeneous group of disorders characterized by abnormal thickening of the volar epidermis (Blaydon and Kelsell, 2014; Maruthappu et al., 2014). A subset of palmoplantar keratodermas are associated with syndromes linked to other cutaneous features (Betz et al., 2012) and also noncutaneous conditions such as hearing loss, cardiomyopathy, and esophageal cancer (Blaydon et al., 2012; Kelsell et al., 2001). Palmoplantar keratodermas specifically associated with defects in hair development include the desmosomal disorders linked to phenotypes such as woolly hair and alopecia (Brooke et al., 2012).

Two adult siblings from a consanguineous family of Pakistani origin, whose parents were first cousins, presented with an autosomal recessively inherited palmoplantar keratoderma, leukonychia, and exuberant curly scalp hair (Figure 1a). Both affected individuals described the progressive development of yellowish thickened scaly skin affecting the palms and soles since 2 years of age, and toenail dystrophy in their teenage years. Examination revealed marked diffuse, verrucous hyperkeratosis with deep fissuring affecting the soles (Figure 1a) and to a lesser extent, the palms. There was no evidence of transgressions. The toenails were dystrophic with onycholysis and leukonychia was also present, most evident in the finger nails. Onychomycosis was excluded by negative fungal culture. No abnormalities of teeth or sweating were identified. The siblings also described having extremely thick, rapidly growing curly scalp hair since childhood, but without excessive hair

growth elsewhere. Neither parent had a similar hair or skin phenotype, and they had no other offspring. Clinical photographs were obtained, and written consent was provided by patients for their publication. Blood samples were collected after written informed consent in adherence with the Declaration of Helsinki principles and approval of the East London and City Health Authority. Whole-exome capture from both siblings was performed using SeqCap EZ Human Exome Library v2.0 (Roche NimbleGen, Madison, WI) and sequenced with 100-bp paired-end reads on the HiSeq 2000 platform (Illumina, San Diego, CA). Resulting reads were mapped to the hg18 human reference genome using the Novoalign alignment tool (Novocraft Technologies Sdn Bhd, Selangor, Malaysia). Sequence variants were called with SAMtools and annotated with ANNOVAR (Wang et al., 2010).

Given the history of parental relatedness, the variants were filtered for homozygous changes shared by the two affected individuals, of which 83 homozygous variants reported either as novel or with an Exome Variant Server (EVS) (NHLBI GO Exome Sequencing Project, Seattle, WA) estimated frequency of less than 0.01 were selected as potential candidates. These candidates included a homozygous C to A transversion, c.C101A, in exon 2 of *FAM83G* (NM_001039999), a gene reported to be mutated in hereditary footpad hyperkeratosis in Kromfohrländer and Irish terrier dog breeds, which presents with fissuring hyperkeratosis of the paws and a bushy coat (Drogemüller et al., 2014; Sayyab et al., 2016). Furthermore, the bushy hair

phenotype of the “woolly” mice (*wly* mouse) has been linked to a 995-bp deletion in *fam83g* (Radden et al., 2013). Therefore, the variant in *FAM83G* presented as an obvious candidate for further analysis.

The homozygous c.C101A variant in *FAM83G* was confirmed by Sanger sequencing in both siblings, and both parents were heterozygous carriers (primer sequences: FAM83G-F: 5' CCGGGCTCATCAGGTCTTT 3' and FAM83G-2R: 5' GAGCGGTCCGAC TTCTGG 3'; Figure 1b). The c.101C>A mutation results in loss of a *Cac8I* restriction endonuclease consensus site and segregation of the mutation with the condition was confirmed by restriction fragment length polymorphism analysis (Figure 1c). The mutation c.C101A is predicted to change an evolutionary conserved alanine to glutamate (p.A34E) in the protein FAM83G. This missense mutation was absent from the database of Single Nucleotide Polymorphisms (dbSNP), ExAC, 1000 genomes, gnomAD, and EVS. It is predicted to be deleterious to the protein structure (Polyphen2 score 1.00, SIFT score 0.00). This residue is conserved across vertebrates (Figure 1c) as well as between members of the FAM83 family of proteins. The FAM83A-H family is characterized by the presence of a conserved N-terminal domain of unknown function: DUFI 669. Like the missense variant, p.A34E, reported in this study, the missense variant, p.R52P, underlying hereditary footpad hyperkeratosis in dogs is also located in the DUFI 669 domain. FAM83G expression is specifically enriched (>fivefold) in the skin compared with 26 other tissue types (Edqvist et al., 2015). FAM83G has been implicated as a regulator of BMP signaling (Vogt et al., 2014).

A skin biopsy obtained from one of the siblings revealed acanthosis of the epidermis (Figure 1e), whereas immunohistochemistry demonstrated a

Accepted manuscript published online 11 November 2017; corrected proof published online 21 February 2018

© 2017 The Authors. Published by Elsevier, Inc. on behalf of the Society for Investigative Dermatology. This is an open access article under the CC BY license (<http://creativecommons.org/licenses/by/4.0/>).

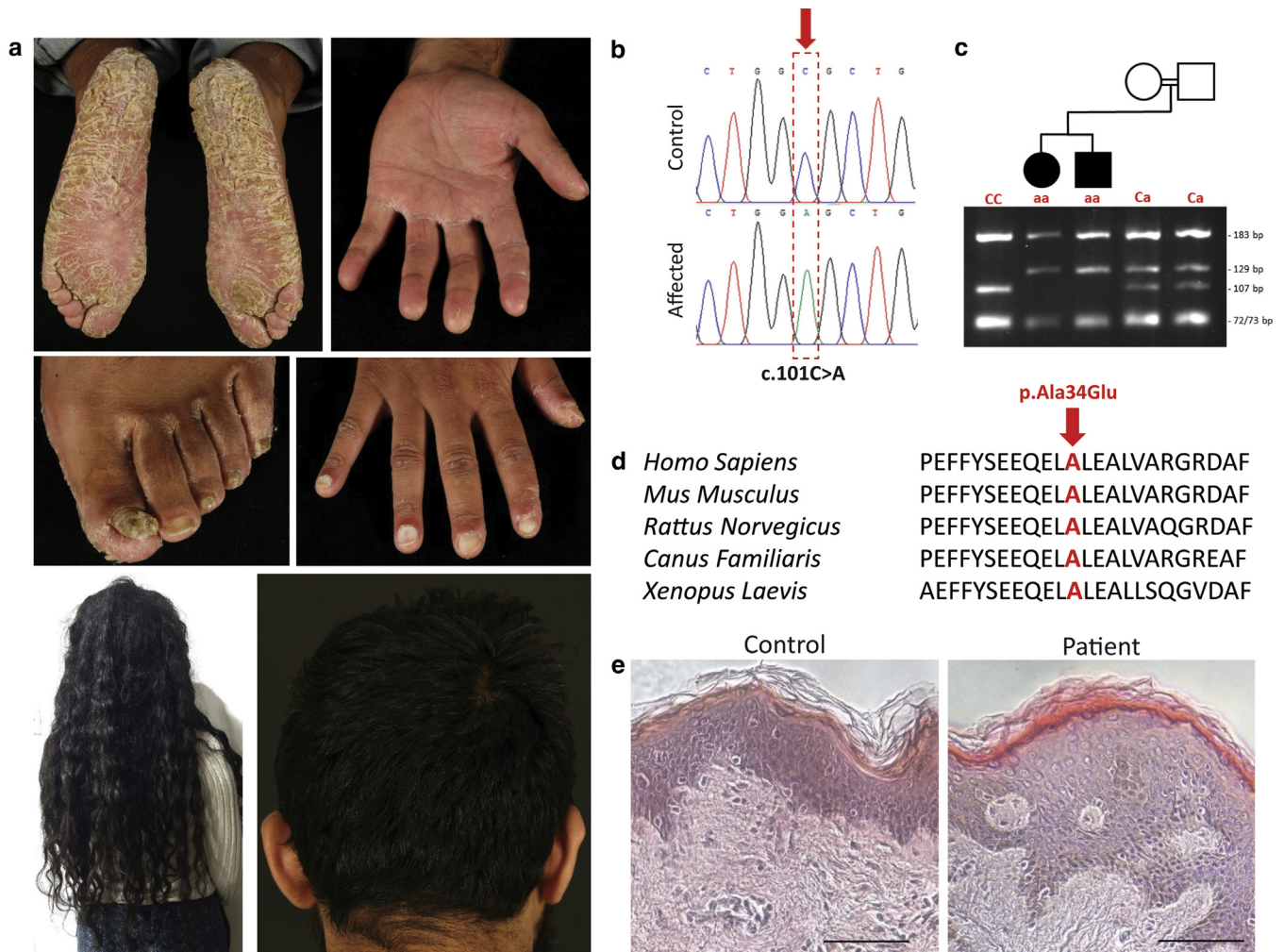

Figure 1. A missense variant in FAM83G is associated with autosomal recessive palmoplantar keratoderma and exuberant scalp hair. (a) Two siblings presented with diffuse palmoplantar keratoderma, displaying marked fissuring particularly affecting the soles, in combination with dystrophic toenails, leukonychia, and thick, bushy scalp hair. (b) Homozygous C to A mutation, c.101C>A, in FAM83G identified by exome sequencing was confirmed by Sanger sequencing. (c) Segregation of the mutation within the family was confirmed by restriction fragment length polymorphism analysis (genotypes in red). (d) The mutation c.101A is predicted to result in the missense variant, p.A34E, in the FAM83G protein affecting an alanine residue (indicated in red) that is evolutionary conserved across vertebrates. (e) Hematoxylin and eosin staining of affected skin reveals acanthosis.

marked reduction in FAM83G (Abcam ab121750, Cambridge, UK) expression compared with control skin (Figure 2a). Upregulation of Ki67 (Abcam ab15580) was evident, and keratin 14 expression (Abcam LL001) was not restricted to the basal layer suggesting dysregulated proliferation.

As keratinocyte and hair growth development has been linked to Wnt signaling, immunohistochemical staining of β -catenin (BD Transduction Labs 610153, Oxford, UK) was performed and increased levels of active β -catenin were seen within cell nuclei of the patient epidermis compared with control (Merck Millipore 05-655 Clone 8E7, Watford, UK) (Figure 2a and b). As nuclear translocation of β -catenin is

induced by activation of Wnt signaling (Greco et al., 2009), FAM83G may be a repressor of Wnt signaling and proliferation.

To investigate the hair phenotype, hair from one sibling and both parents were obtained. Confocal imaging showed membrane-bound deposits on the outer cuticle of the hair shaft present in the affected sibling but absent in both parents (Figure 2b). Transmission electron microscopy revealed consistent regions of poorly differentiated cuticle cells possibly deriving from the inner root sheath (Figure 2c). FAM83G expression within hair follicles from the back skin of control mice was investigated. FAM83G was found to be expressed during the anagen growth

phase (P28) (Figure 2d) and exhibited high levels of staining intensity at the inner root sheath and in the dermal papilla. The expression of FAM83G appeared to be maintained in catagen/early telogen (P42), within the inner root sheath (Figure 2e). FAM83G has previously been identified as a differentially expressed gene in adult mouse hair bulge stem cells compared with dermal papilla cells during telogen (P56) (Greco et al., 2009).

Our findings highlight a key role for FAM83G in the homeostasis of the palmoplantar epidermis and hair. Dampened Wnt/ β -catenin signaling is a feature of several common forms of hair loss, including alopecia areata and androgenetic alopecia. Further studies

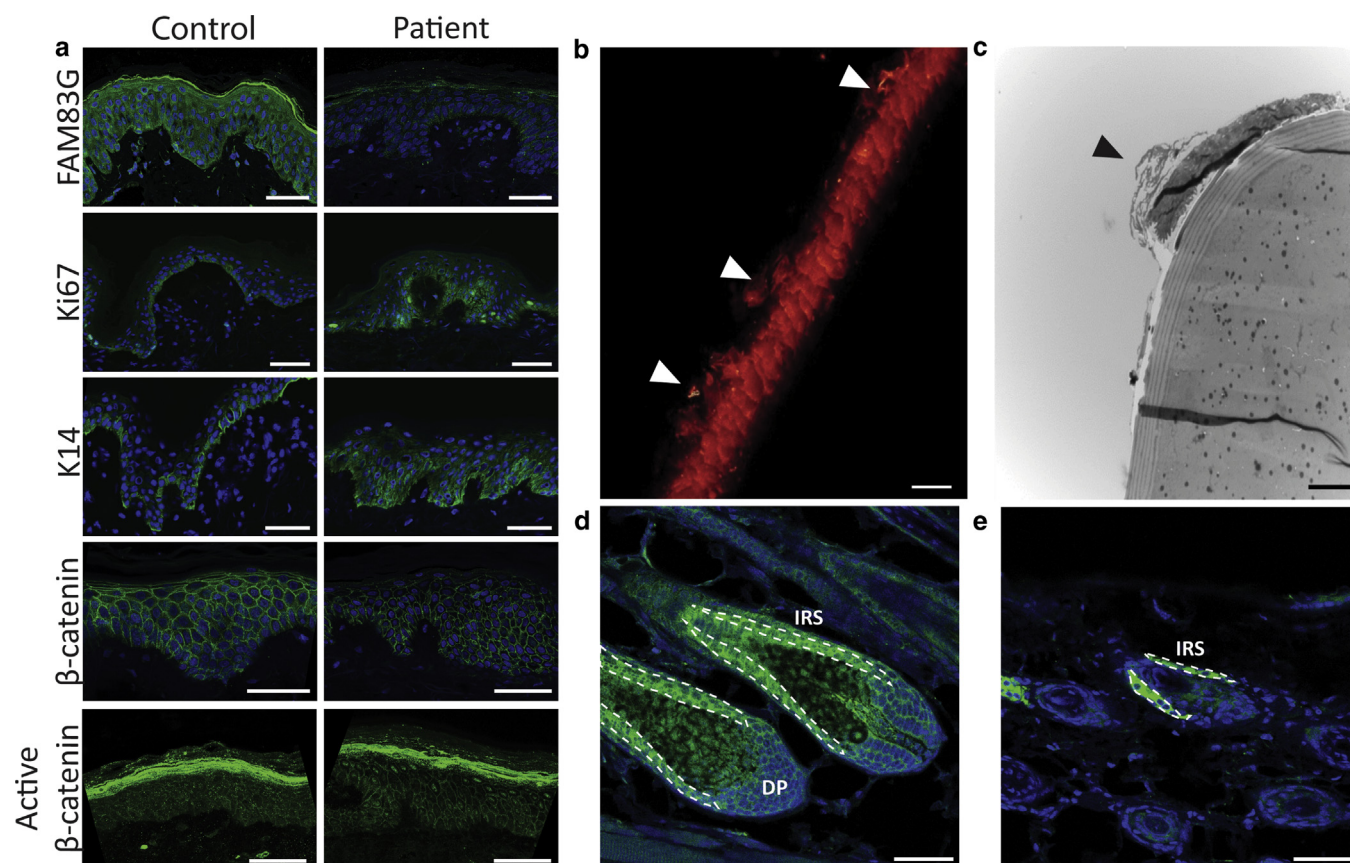

Figure 2. Immunohistochemical analysis of patient skin reveals a hyperproliferative phenotype with hair shaft abnormalities. (a) Patient epidermis displays reduced FAM83G expression, marked upregulation of Ki67 and keratin 14 (K14), and increased active nuclear β -catenin expression compared with healthy control (scale bar: 50 μ m). (b) Confocal imaging of the hair shaft from the affected sibling shows membrane-bound deposits on the outer cuticle of the hair shaft (scale bar: 25 μ m). (c) Transmission electron microscopy of a cross section of the affected siblings' hair shaft shows the regions of poorly differentiated cells defined by transcriptomics and antibody-based profiling. (d) FAM83G is expressed within the murine hair follicle during anagen and (e) in catagen/early telogen (scale bar: 50 μ m). DP, dermal papilla; IRS, inner root sheath.

of FAM83G, in particular regarding its role in hair biology and the hair cycle, may support targeting FAM83G and associated pathways in scalp hair disorders.

ORCID

David P. Kelsell: <http://orcid.org/0000-0002-9910-7144>

CONFLICT OF INTEREST

The authors state no conflict of interest.

ACKNOWLEDGMENTS

TM holds a MRC Clinical Research Training fellowship (MR/K002740/1). The study was supported, in part, by the 2016 CHANEL-CERES research award to DPK.

Thiviyan Maruthappu^{1,4}, Lisa A. McGinty^{1,4}, Diana C. Blaydon^{1,4}, Benjamin Fell¹, Arto Määttä², Rebecca Duit², Tim Hawkins², Kristin M. Braun¹, Michael A. Simpson³, Edel A. O'Toole^{1,5,*} and David P. Kelsell^{1,5,*}

¹Blizard Institute, Barts and the London School of Medicine and Dentistry, Queen Mary

University of London, London, UK;

²Department of Biosciences, Durham University, Durham, UK; and ³Division of Genetics and Molecular Medicine, King's College London, London, UK

⁴These authors contributed equally to this work.

⁵The last two authors share senior authorship.

*Corresponding author e-mail: e.a.otoole@qmul.ac.uk or d.p.kelsell@qmul.ac.uk

REFERENCES

- Betz RC, Cabral RM, Christiano AM, Sprecher E. Unveiling the roots of monogenic genodermatoses: genotrichoses as a paradigm. *J Invest Dermatol* 2012;132(Pt 2):906–14.
- Blaydon Diana C, Etheridge Sarah L, Risk Janet M, Hennies H-C, Gay Laura J, Carroll R, et al. RHBDF2 mutations are associated with tylosis, a familial esophageal cancer syndrome. *Am J Hum Genet* 2012;90:340–6.
- Blaydon DC, Kelsell DP. Defective channels lead to an impaired skin barrier. *J Cell Sci* 2014;127: 4343–50.
- Brooke MA, Nitou D, Kelsell DP. Cell-cell connectivity: desmosomes and disease. *J Pathol* 2012;226:158–71.
- Drogemuller M, Jagannathan V, Becker D, Drogemuller C, Schelling C, Plassais J, et al.

A mutation in the FAM83G gene in dogs with hereditary footpad hyperkeratosis (HFH). *PLoS Genet* 2014;10:e1004370.

Edqvist P, Fagerberg L, Hallstrom B, Danielsson A, Edlund K, Uhlén M, et al. Expression of human skin-specific genes defined by transcriptomics and antibody-based profiling. *J Histochem Cytochem* 2015;63:129–41.

Greco V, Chen T, Rendl M, Schober M, Pasolli HA, Stokes N, et al. A two-step mechanism for stem cell activation during hair regeneration. *Cell Stem Cell* 2009;4:155–69.

Kelsell DP, Di W-L, Houseman MJ. Connexin mutations in skin disease and hearing loss. *Am J Hum Genet* 2001;68:559–68.

Maruthappu T, Scott CA, Kelsell DP. Discovery in genetic skin disease: the impact of high throughput genetic technologies. *Genes* 2014;5:615–34.

Radden LA II, Child KM, Adkins EB, Spacek DV, Feliciano AM, King TR. The wooly mutation (wly) on mouse chromosome 11 is associated with a genetic defect in Fam83g. *BMC Res Notes* 2013;6:189.

Sayyab S, Viluma A, Bergvall K, Brunberg E, Jagannathan V, Leeb T, et al. Whole-genome sequencing of a canine family Trio reveals a FAM83G variant associated with hereditary

footpad hyperkeratosis. G3 (Bethesda, Md) 2016;6:521–7.

Vogt J, Dingwell KS, Herhaus L, Gourlay R, Macartney T, Campbell D, et al. Protein associated with SMAD1 (PAWS1/FAM83G) is a substrate for type I bone morphogenetic protein

receptors and modulates bone morphogenetic protein signalling. *Open Biol* 2014;4:130210.

Wang K, Li M, Hakonarson H. ANNOVAR: functional annotation of genetic variants from high-throughput sequencing data. *Nucleic Acids Res* 2010;38:e164.



This work is licensed under a Creative Commons Attribution 4.0 International License. To view a copy of this license, visit <http://creativecommons.org/licenses/by/4.0/>



Large Deletions Targeting the Triple-Helical Domain of Collagen VII Lead to Mild Acral Dominant Dystrophic Epidermolysis Bullosa

Journal of Investigative Dermatology (2018) 138, 987–991; doi:10.1016/j.jid.2017.11.014

TO THE EDITOR

Dystrophic epidermolysis bullosa (DEB) is a genetic blistering disorder associated with anomalies of collagen VII (C7), which builds the anchoring fibrils (AFs) at the dermal-epidermal junction. More than 900 *COL7A1* mutations have been reported (accessible at <https://www.deb-central.org>). However, the pathomechanisms determining the clinical variability have been only partially discovered, and therapeutic needs are still unmet. Here, we have identified monoallelic large intragenic *COL7A1* deletions, which eliminate parts of the triple-helical domain, as a molecular mechanism of mild DEB, previously unreported to our knowledge.

In our series of 272 DEB patients (Kern et al., 2006, 2009; van den Akker et al., 2011), *COL7A1* mutations were found in 98.53% of patients; we failed to find *COL7A1* mutations in four patients. After patients gave written informed consent, EDTA blood and skin samples were obtained, and the study was approved by the ethics committee of the University of Freiburg. Using multiplex ligation-dependent probe amplification, we found monoallelic intragenic large *COL7A1* deletions in two patients in whom Sanger sequencing and whole-exome sequencing had failed to identify mutations. Patient 1 was an offspring of unrelated healthy Mongolian parents. At birth, she had skin defects on the

lower legs and was considered to have transient bullous dermolysis of the newborn with intraepidermal deposition of C7 and remnants of AF (Fassihi et al., 2005). She developed acral blisters, which healed with milia and scars, and nail loss (Figure 1a). Her younger sister was similarly affected. Patient 2 was a German man who presented with blistering since early childhood; scars predominantly on elbows, knees, and lower legs; and nail loss in adulthood (Figure 1b). He was the only affected individual in his family.

The breakpoints of the *COL7A1* deletions were shown by amplifications and Sanger sequencing over the deletion borders. In patient 1, the breakpoints were in exon 70 and 99 (c.5794_7515del) and were predicted to result in the in-frame deletion of 574 amino acids (p.Leu1932_Gly2505del) (Figure 1c), corresponding to approximately one third of the collagenous domain (Figure 1e). This deletion was found in the patient's sister but not in her unaffected parents, although a low level of mosaicism was detected in her father, explaining the recurrence of the mutation in the offspring. The deletion found in patient 2 started at the exon and intron 45 border and ended in intron 85 (c.4600_6750+25del) (Figure 1d). The breakpoints on cDNA and protein levels cannot be precisely predicted because at least two splice sites might be disturbed. The deletion might include in-frame exons 45–85 or

exons 46–85. On the protein level, the deletion eliminates almost half of the collagenous domain and presumably spans approximately 717 amino acids (p.Pro1536_Glu2252del). The deletion occurred de novo, being excluded in both unaffected parents.

The consequences of p.Leu1932_Gly2505del were analyzed in keratinocytes and skin samples of patient 1. *COL7A1* mRNA was increased by threefold, as was C7 abundance in cell lysates and conditioned media of mutant keratinocytes (Figure 1f and g). A band corresponding to a smaller protein was detected both in lysates and media, showing that C7^{p.Leu1932_Gly2505del} is produced and secreted together with the full-length protein in patients' cells. In agreement with this, immunoreactivity for C7 was similar in patient 1 and control skin samples (Figure 1h). Transmission electron microscopy showed shorter (mean length = 89.39 vs. 136.7 nm) and fewer AFs (28 vs. 41 AFs/15 μm lamina densa) in patient 1 compared with normal skin (Figure 1i) (Tidman and Eady, 1984, 1985). These results suggest that C7^{p.Leu1932_Gly2505del} could assemble into AFs to be incorporated at the dermal-epidermal junction and to be, at least in part, functional. Based on the observed similar phenotype in patient 2, we have assumed that c.4600_6750+25del has analogous consequences, although no skin samples of the patient were available for verification.

To explore the functionality of truncated C7 lacking large parts of the collagenous domain, we generated two deletion constructs by eliminating either exons 45–85 (C7^{Δ45–85};

Abbreviations: AF, anchoring fibrils; C7, collagen VII; DEB, dystrophic epidermolysis bullosa

Accepted manuscript published online 24 November 2017; corrected proof published online 2 March 2018

© 2017 The Authors. Published by Elsevier, Inc. on behalf of the Society for Investigative Dermatology.