

Durham Research Online

Deposited in DRO:

03 March 2020

Version of attached file:

Published Version

Peer-review status of attached file:

Peer-reviewed

Citation for published item:

Snoddy, Anne Marie and Buckley, Hallie and King, Charlotte and Kinaston, Rebecca and Nowell, Geoff and Gröcke, Darren and Duncan, Warwick and Petchey, Peter (2020) 'Captain of all these men of death' : an integrated case study of tuberculosis in nineteenth-century Otago, New Zealand.', *Bioarchaeology international*, 3 (4). pp. 217-237.

Further information on publisher's website:

<https://doi.org/10.5744/bi.2019.1014>

Publisher's copyright statement:

Additional information:

Use policy

The full-text may be used and/or reproduced, and given to third parties in any format or medium, without prior permission or charge, for personal research or study, educational, or not-for-profit purposes provided that:

- a full bibliographic reference is made to the original source
- a [link](#) is made to the metadata record in DRO
- the full-text is not changed in any way

The full-text must not be sold in any format or medium without the formal permission of the copyright holders.

Please consult the [full DRO policy](#) for further details.

“Captain of All These Men of Death”: An Integrated Case Study of Tuberculosis in Nineteenth-Century Otago, New Zealand

Anne Marie E. Snoddy,^{a*} Hallie R. Buckley,^a Charlotte L. King,^a
Rebecca L. Kinaston,^a Geoff Nowell,^b Darren R. Gröcke,^b
Warwick J. Duncan^c and Peter Petchey^d

^aDepartment of Anatomy, University of Otago, Dunedin, Otago, 9018, New Zealand

^bDepartment of Earth Sciences, Durham University, Durham DH1 3LE, United Kingdom

^cDepartment of Oral Sciences, University of Otago, Dunedin, Otago, 9018, New Zealand

^dDepartment of Archaeology, University of Otago, Dunedin, Otago, 9018, New Zealand

*Correspondence to: Anne Marie E. Snoddy, Department of Anatomy, University of Otago,
270 Great King St., Dunedin, Otago, 9018, New Zealand
e-mail: annie.sohler@otago.ac.nz

ABSTRACT The South Island of New Zealand saw several major waves of migration in the mid-nineteenth century, predominantly from Europe but also with an ethnically distinct Chinese presence. The rural community of Milton, Otago, was a settler community established primarily by immigrants from the United Kingdom in search of a better quality of life. However, these settlers faced unique challenges related to surviving in an isolated location with very little infrastructure compared to their origin populations. In 2016, excavation was undertaken at St. John’s burial ground, Milton, with the object of using bioarchaeological methods to elucidate the lived experience of the first organized European settlement of this region, particularly in terms of health and disease. Here we present a case study of Burial 21 (B21), a male individual of known identity and a documented cause of death. We use biochemical and paleopathological methods to ground-truth his written history, which includes a period of invalidism due to tuberculosis, and discuss the implications of our findings for the community, provision of care, and quality of life in rural colonial New Zealand.

Keywords: paleopathology; *Mycobacterium tuberculosis*; bioarchaeology of care

He maha tonu ngā hekenga tāngata ki Te Waka a Māui i ngā tau kei waenga pū o te rau tau 1800, ko te nuinga nō Ūropi, heoi he tokomaha tonu nō Haina. Nā ngā manene nō Peretānia te hāpori o Milton i whakatū ki Tokomai-raro, i Ōtākou, i tō rātou hiahia ki tētehi oranga kounga ake i tō rātou oranga i Peretānia. Heoi, ko ētehi o ngā wero nui i tau ki ngā manene nei i ahu mai i te noho pūreirei ki tētehi wāhi kāore rawa ngā ratonga i rite ki ngā wāhi i ahu mai ai rātou. I te tau 2016, i hahu kōiwi i te urupā o Hato Hone, i Milton, hei whakamātau i te kaha o te ora me ngā momo mate i pā atu ki ngā tāngata whai i noho i te rohe nei. Nei rā he ripoata mō tētehi kua hahua, kua tapaina ko B21, he tāne ia, ko tōna ingoa kua mōhiotia, ko tōna mate kua āta tuhia. Kua āta whakamātau-ria ōna kōiwi me ōna toenga kiko mō ngā tohu ora me ngā tohu mate, kia mārāma ai mena rānei e hāngai ana ngā tuhinga rongoā mōna, ngā mea i tuhia nōna e takatū ana, tae atu ki te wā i tūroro ia i te mate kōhi, ki ngā tohu e puta ana i te mātauranga Rongoā-Koiora ō nāiane. Ka matapakina ngā hīroutanga o ngā kitenga me te māramatanga kua puta i tēnei rangahau e pā ana ki te hāpori, ki ngā ratonga hauora, me te kounga o te oranga mō te hunga noho tuawhenua i tērā wā i Aotearoa.

Yet the captain of all these men of death that came against him to take him away, was the consumption, for it was that that brought him down to the grave.

—John Bunyan, *The Life and Death of Mr. Badman* (1680)

In the mid- to late nineteenth century, waves of immigrants traveled to New Zealand in search of new opportunities; most were European, but the Chinese formed a distinctive minority group (Mackay 1992). Many of these immigrants settled in the Otago region, establishing towns, industries, and farms and adapting to their new biological and cultural environments (Holland 2013; Mackay 1992). While there is a vast literature on some aspects of New Zealand settlement (e.g., goldfields history), historical sources often lack information on the lived experiences of women, children, the sick, and the disenfranchised (White 2017). Archaeology is often the sole avenue of inquiry regarding these individuals, but here too there are gaps where individual voices and agency are hard to determine (Landon and Tumberg 1996). Few aspects of colonial health have been examined archaeologically (I. Smith and Garland 2012; White 2017). Bioarchaeological research—the analysis of human skeletal remains from archaeological contexts—allows us to reconstruct individual narratives, something that is lacking through historical or archaeological inquiry alone (Larsen 2015).

The last two decades have witnessed a movement away from published case studies in bioarchaeology and an increasing awareness of the benefits of investigating assemblage-level trends in health and disease in the past (DeWitte and Stojanowski 2015; Waldron 2007; Yaussey et al. 2016). Although case studies can provide important information on unusual conditions (e.g., Prates et al. 2011; Suzuki 1987), they do not produce statistically quantifiable data on changes in disease prevalence over time. However, it is important to remember in all bioarchaeological inquiry that each data point in an assemblage represents an individual whose lived experience is just as important as quantifiable population-level analyses. The bioarchaeology of care (BoC) model (Tilley 2015; Tilley and Oxenham 2011) is one means of exploring the functional impact of disability or disease in a single person and provides more-nuanced information about past communities that is not visible through paleoepidemiological analysis alone. This approach integrates osteobiographical information with social theory to characterize the familial and/or community response to debilitating pathologies (Tilley and Oxenham 2011; Vlok et al. 2017).

Here we explore the social fabric of European colonial communities in New Zealand by examining the

life history of a man of known identity and cause of death from nineteenth-century Otago, New Zealand, with both documentary and skeletal evidence of tuberculosis. Tuberculosis, an infection that often has a prolonged disease course, can have a devastating impact on the quality of life of its host for months or years. The clinical impact of this condition means that its sufferers require some form of social support if they are to survive for an extended period of time. The case examined in this article provides a unique opportunity to apply the BoC model as an interpretative framework. Osteobiographies are generally constructed from macroscopic observations of the bones and teeth of deceased individuals. However, an individual's life course can be more thoroughly assessed by also examining the tissues that develop during growth and alter again as the body ages (Agarwal 2016). This article therefore includes chemical analyses of the diet and origins of this individual to build an integrated case study of this man's life and death.

1. Introduction

1.1. European settlers in nineteenth-century Otago

During the nineteenth century, numerous diasporas saw millions of men, women, and children leave the “Old World” to start fresh lives in the “New World.” One small episode in this series of events was the establishment of the settlement of Otago in southern New Zealand as a joint venture between the Lay Association of the Free Church of Scotland and the New Zealand Company, which purchased 144,600 acres of land in coastal Otago from Ngai Tahu (the local Māori tribe) in 1844. The first two ships carrying settlers, the *John Wickliffe* and the *Philip Laing*, arrived in March and April 1848 with 97 and 247 emigrants aboard, respectively (Hocken 1898:94; Olssen 1984:33). The new settlement, centered on Dunedin at the head of Otago Harbour, grew slowly, reaching just 2,262 people in 1859. However, the discovery of gold in inland Central Otago sparked a series of gold rushes in 1861–62 accompanied by a massive influx of people to the province. By 1864 the population of Dunedin had reached 15,790 and the previously sparsely inhabited interior was scattered with small towns and villages linked by a rudimentary road and track system (McDonald 1965:44, 51). While most of the miners were men, some brought their wives and families with them, and storekeepers, hotelkeepers, packers, and barmaids all contributed to the mix. As the gold rushes waned, some goldfields inhabitants chose to settle permanently as farmers or merchants. This study centers on the

colonial settlement of Milton, a largely farming community established in 1850. Milton is located approximately equidistant between the Tuapeka goldfields (the site of the first major Otago gold rush, in 1861) and Dunedin, and it provided agricultural products (e.g., wool, flour, and oatmeal) to both locations (Sumpter and Lewis 1949). Milton was also an appealing location for former gold miners looking to settle in the region in the mid-1860s (Sumpter and Lewis 1949).

Milton in the mid-1800s was still very much a frontier community with little infrastructure (Sumpter and Lewis 1949). Although the first general medical practitioner arrived in 1856, the nearest hospitals were in Dunedin and Lawrence (from 1860), each of which involved a 50 km journey over rough terrain. Victims of illness or accident were typically cared for by family in their own homes, and community support would have been essential for long-term invalid care (Sumpter and Lewis 1949). This article aims to create a socially contextualized osteobiography of the life course of a single individual from St. John's burial ground, Milton (B21).

1.2. Tuberculosis: Pathogenesis and functional impact

Tuberculosis (TB) is a chronic bacterial infection caused by a complex of organisms within the genus *Mycobacteria* (MTB complex; Bos et al. 2014; Osoba 2004; Wilbur and Buikstra 2006). The transmission of TB is facilitated by close contact and poor sanitation (World Health Organization 2009). Although bioarchaeological evidence suggests that TB was present in New Zealand prior to European colonization, nineteenth-century settlers appear to have brought with them a new form of the disease to which the indigenous Māori populations had not been previously exposed (Buckley et al. 2010; Woodward and Blakely 2014). The etiology of TB in New Zealand is the subject of ongoing and as yet unpublished paleopathological and biomolecular investigation. The question of the antiquity of TB, changing pathogen virulence, and host adaptation is important for understanding paleopathological and historical epidemiology of TB in New Zealand, but such is beyond the scope of this article.

In the modern global context, the usual route of TB transmission is via droplet inhalation, with the lungs serving as the site of initial infection and potential dissemination to other organs occurring after a period of latency (Madkour 2004). The exception to this is *M. bovis*, which is transmitted through ingestion of infected meat or milk and disseminates from the intestines (Abter et al. 1995:78). Primary pulmonary

infection generally occurs in childhood and is usually subclinical (Karakousis et al. 2017). The initial pulmonary infection initiates a strong cell-mediated immune response, which usually results in the resolution of the disease into latency (Karakousis et al. 2017). Containment of MTB is accomplished by the formation of granulomas: a conglomeration of immune cells (primarily macrophages) that serves to contain an infection or foreign body that cannot be completely cleared through phagocytosis (Davies and Ramakrishnan 2008; Philips and Ernst 2012:364). In the majority of cases, MTB will never emerge from this latent state. However, in 5–10% of infected individuals the granulomatous sequestering response becomes compromised by decreased immunocompetence due to advancing age, comorbid infection, or malnutrition, and this results in active secondary infection (Cegielski and McMurray 2004; Philips and Ernst 2012). Alternatively, reinfection from an exogenous source may also result in active secondary tuberculosis, although this is clinically less common (Madkour et al. 2004). The majority of secondary tuberculosis infections will affect the lungs, resulting in the formation of additional granulomatous tissue with a necrotic center (Akhtar and Mana 2004; Madkour et al. 2004). The formation of this necrotic center within granulomatous tissue is called “caseation” and is a hallmark of both pulmonary and extrapulmonary secondary tuberculosis infection (Akhtar and Mana 2004:154). The tissue necrosis caused by caseating granulomas has devastating effects on the lungs of the host. Secondary pulmonary tuberculosis (“phthisis” or “consumption”) is associated with a productive (often bloody) cough, pleural effusion, and progressive respiratory failure (Karakousis et al. 2017; Madkour et al. 2004). Left untreated, disease resolution or death typically occurs within three years (Tiemersma et al. 2011). Without medical intervention, mortality from secondary pulmonary infection is likely, with some epidemiological estimates as high as 83% (Tiemersma et al. 2011).

In approximately 15% of individuals, reactivation of latent infection will result in dissemination of MTB from the lungs via the lymphatic or vascular system (Shah and Chida 2017). Virtually any organ within the body can be involved; however, because MTB requires an oxygen-rich environment for reproduction, regions plentiful in O₂ such as the trabecular bone of the vertebral bodies of the spine and synovial joints are preferentially affected (Moulding 1994). Skeletal involvement is quite rare, occurring in only ~3–5% of cases (Jaffe 1972; Resnick and Niwayama 1995a). The mechanism of dissemination to osseous tissue is likely hematogenous rather than lymphatic, as destructive lesions are most commonly found in highly

—1
—0
—+1

vascularized regions of the skeleton (Jaffe 1972; Resnick and Niwayama 1995a). The spine is the most common site of skeletal lesions, followed by the hip (acetabulum and proximal femur), knee, wrist, and other synovial joints, although any skeletal element, including the cranium, may be affected (Resnick and Niwayama 1995a; Tuli 2016).

Although the individual experience of disease will vary, secondary pulmonary tuberculosis has a profound functional impact on the sufferer. The disease course of secondary tuberculosis can be prolonged, particularly if the infection disseminates outside the lungs. Skeletal tuberculosis in particular can result in slowly progressing destructive lesions within the spine or the joints of the limbs (Resnick and Niwayama 1995a). Vertebral bodies may collapse, resulting in permanent deformation of the spine, and joint destruction can cause immobility from pain or the pathological fusion of bones (Resnick and Niwayama 1995a; Tuli 2016). The systemic pathogenesis of the disease means that the sufferer will be prone to a number of secondary negative effects, including increased susceptibility to other infections, malnutrition, and lethargy (see section 4.4).

2. Materials and Methods

2.1. The site: St. John’s burial ground, Milton

There is always a damp vapour arising, highly prejudicial to the health of the inmates, and especially the children.

—Milton medical officer,
Dr. MacBean Stewart (1875)

The burial ground of the Anglican church of St. John (Archaeological Site H45/56) was established in 1860 to serve the growing farming community of Milton (formerly known as Tokomairiro) (Petchey et al. 2017; see Fig. 1). The majority of burials date to the 1860s and 1870s, and the burial ground became disused after 1926. Only a handful of interments took place after 1900, because the focus of the community shifted to the west after the main road was rerouted, and the secular Fairfax Cemetery became the favored interment ground (Petchey et al. 2017). The Tokomairiro Project 60, a community group formed to preserve St. John’s burial ground, has collected a substantial amount of historical documentation on the site and the individuals interred there, including a burial register. Death certificates with cause of death for 56 individuals have also been recovered and indicate a high burden of mortality due to tuberculosis ($n=11$; 19.6%), accident ($n=6$; 10.7%), and obstetric complications ($n=5$; 8.9%). Respiratory diseases (e.g.,

pertussis, asthma, bronchitis, pulmonary tuberculosis) account for approximately one-third of the recorded deaths, and the Milton medical officer reported an overall mortality rate of 60% in 1875 (MacBean Stewart 1875). The historical epidemiology of the St. John’s burial ground will be reported in detail in a forthcoming publication. However, as this town was in its infancy, the detailed documentation regarding health care and general community health is limited.

In December 2016 an excavation of St. John’s burial ground was carried out by a joint team from the University of Otago departments of archaeology and anatomy (Petchey et al. 2017). The objectives of this excavation were to identify the boundaries of the burial ground and to conduct bioarchaeological analysis of the individuals disinterred. Twenty-five graves containing 27 individuals, including two double infant/child burials, were recovered. Sixteen of these graves were found outside of the existing fenced area. An additional three grave cuts were identified but were not excavated due to time constraints. The preservation of the burials from St. John’s was highly variable, ranging from excellent to a complete absence of bone in most of the infant and young child graves. In the case of these non-adults only teeth and hair were present. Of the adults, only a few had skeletal preservation of a standard where detailed osteological observations of disease could be made. A full report on the bioarchaeology of all the individuals excavated from St. John’s is forthcoming. However, poor dental health in the form of caries, antemortem tooth loss, and periodontal disease was ubiquitous in the adults at the site. Antemortem trauma in the form of rib and limb fractures was common among the adults, and a case of perimortem trauma, probably causing death, was also observed. No other gross infectious pathology such as that suffered by B21 was found.

2.2. Burial 21

B21 was in a row of burials facing one of two parallel gravel paths that ran through the graveyard. The burial was within a wooden coffin of the traditional “single break” style (i.e., wider at the shoulders and tapering to the head and feet). The coffin was 77 inches (1.95 m) long, of an average “adult” size. It was wrapped in a black fabric, with embossed lead/tin alloy decorative metal strips around the edges of the lid and coffin sides. There were six plain cast-iron coffin handles. These features were typical of many of the excavated burials at Milton. Notable for B21, however, was the presence of a legible coffin plate and evidence of a painted design on the coffin’s top fabric. Unfortunately, this design was too degraded to identify any detail, other than noting it was extensive and ornate. The coffin had evidently retained its integrity for some

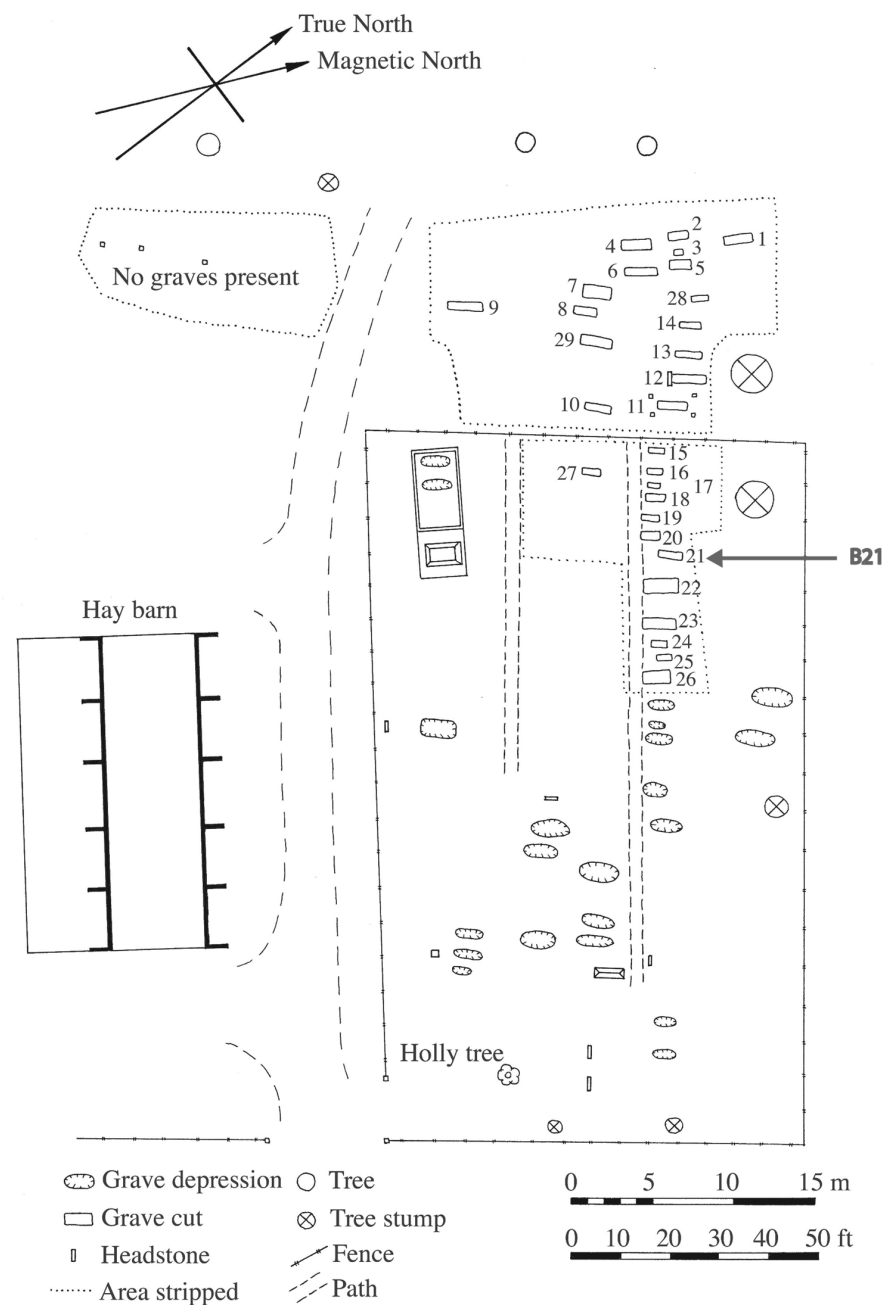

Figure 1. Map of the burial ground of the Anglican church of St. John, Milton.

time after burial, as it had filled with water, causing many skeletal elements to become disarticulated. Only later did the top collapse, stopping any further movement of bones.

B21 was identified from the name, date of death, and age at death painted onto his partially preserved coffin plate. While his identity is known, we will not be publishing his name. A death certificate, dated 5 July 1873, gives his occupation as “labourer” and his cause of death at the age of 42 years as “Pneumonic

phthisis haemorrhage” (Fig. 2). Historical records tell us that B21 was born in Mitcham, London, in 1830 and initially immigrated to Hobart, Australia, in 1856. He traveled to Otago in 1861 following the discovery of gold at Gabriel’s Gully, Lawrence. His family followed him in 1862 and they settled in Helensbrook, near Milton (Findlay et al. 2016:69). He remained here until his death and was survived by his wife and their 11 children. B21 was a member of the Court Bruce of the Ancient Order of Foresters (AOF), one of the

—1
—0
—+1

REGISTRAR'S RETURN OF ALL ENTRIES OF DEATHS IN THE REGISTER-BOOK FOR THE DISTRICT OF <i>St. Andrews</i> DURING THE QUARTER ENDING THE <i>31st</i> OF <i>March</i> 1873.									
Number	Where Born and Where	Name and Surname	Sex	Age	Rank or Profession	Cause of Death	Signature, Description, and Residence	When Buried	Signature of Registrar
<i>194</i>	<i>St. Andrews</i>	[REDACTED]	<i>Male</i>	<i>42</i>	<i>Labourer</i>	<i>Medical Certificate of J. Ferguson Esq. Pneumonic Phthisis Hemorrhage</i>	<i>Medical Officer St. Andrews</i>	<i>15 July</i>	<i>J. Ferguson</i>

Figure 2. Death certificate for Burial 21, listing cause of death as “Pneumonic phthisis haemorrhage.”

self-help friendly societies that existed in this period prior to any formal social welfare system. In the last 11 months of B21’s life the AOF helped support him and his family, paid for his funeral, and then raised funds to help his widow pay off a remaining debt on the family house (*Bruce Herald* 11 February 1873, 10 October 1873). The role of the Ancient Order of Foresters is explored in more detail below.

The skeletal remains of B21 consisted of a well-represented (>75% of elements present) adult individual (Fig. 3). Preservation was variable throughout the skeleton; the cortices showed little evidence of erosion and minimal warping. However, the metaphyses of most long bones were fragmented or absent, and the cranial vault had collapsed. All vertebrae were represented, but the cervical, upper thoracic, and sacral regions were highly fragmentary. The os coxae were represented by iliae and ischia only.

2.3. Skeletal and dental analysis methods

Biological identity was estimated using standard methods outlined in Buikstra and Ubelaker (1994). Sex was assessed via cranial sexual dimorphism (Acsádi and Nemeskéri 1970) and greater sciatic notch morphology (Walker in Buikstra and Ubelaker 1994). Age was estimated primarily via the degenerative changes to the auricular surface (Lovejoy et al. 1985), with dental attrition (B. H. Smith 1984) employed as a secondary method. Broad age-at-death categories (20–34 years, 35–49 years, and 50+ years) were employed to account for the large margin of error that accompanies adult age-estimation methods. Stature was estimated via metric analysis of the left femur (measured in situ prior to lifting) (Trotter and Gleser 1958).

All surfaces of all skeletal elements were examined macroscopically for abnormalities of bony proliferation, destruction, density, size, and shape after Ortner (2003:49). Digital radiographs in antero-posterior and lateral views were taken of any elements that exhibited macroscopic pathology. Because both Otago and the United Kingdom are high-risk environments for vitamin D deficiency, dental radiographs (CDR Dicom, Sirona Dental Inc.) were obtained to screen for



Figure 3. Excavated grave of B21 with skeletal remains in situ.

abnormalities in pulp-chamber morphology indicative of childhood rickets after D’Ortenzio et al. (2018). Computed tomography (CT) scans in the sagittal and coronal planes (Siemens Somatom Emotion 16 slice scanner) were obtained of the left femur and the os coxae to further assess observed macroscopic lesions. The dentition of B21 was assessed for linear enamel hypoplasia (LEH) and other lesions under fluorescent and incandescent lighting using (1.75x) magnification and a dental pick when necessary. All teeth were recorded using the Fédération Dentaire Internationale system (Keiser-Nielsen 1971).

2.4. Isotopic analysis of diet and origins

Isotopic proxies for place of origin and childhood and adult diet were used to both corroborate the historical record and add to our knowledge of B21’s life experience. Strontium isotopes in dental enamel were used to establish where B21 lived during childhood (per Bentley 2006; Montgomery 2010; Montgomery et al. 2010), while carbon and nitrogen isotopes in B21’s dentinal and bone collagen and his hair were studied to establish diet during life (per Ambrose and Norr 1993; Lee-Thorp 2008; Makarewicz and Sealy 2015). Characteristic changes to carbon and nitrogen isotopic ratios associated with episodes of serious metabolic or nutritional stress were also explored (e.g., Beaumont and Montgomery 2016; Fuller et al. 2005). Both

-1—
0—
+1—

Table 1. Isotopic samples taken from B21.

Tissue Sampled	Formation Time	Isotopes Analyzed	Aspect of Life
Dental enamel (left mandibular canine)	0.9–5.5 years (AlQahtani et al. 2010)	Sr, C, O	Place of residence, childhood diet
Dentinal collagen (sampled incrementally)	0.9–13 years (AlQahtani et al.2010)	C, N	Dietary change during childhood, possible physiological stress
Bone collagen (ulna)	Last <10 years of life (Hedges et al. 2007)	C, N	Average adult diet while in New Zealand
Hair (sampled incrementally); sample = 4 cm	Leading up to time of death 1 cm = 1 month (O’Connell et al. 2001)	C, N	Diet close to death, possible physiological stress

hair and dentinal collagen were sampled incrementally to allow us to examine changes in diet throughout their formation time. This multi-isotope, multi-tissue approach has the potential to give more nuanced insight into the individual’s life course than from single tissues. In this case we were particularly interested in assessing whether his childhood diet differed from his adult diet. The preservation of his hair may also provide information on metabolic state in the months leading up to his death. Tissues sampled in this study and the time period they represent are given in Table 1.

Collagen samples were prepared using a modified Longin (1971) method, with incremental dentine analysis conducted according to Beaumont et al. (2013b), method 2. Both collagen and hair increments were analyzed using a Costech Elemental Analyzer (ECS 4010) connected to a Thermo Delta V Advantage isotope ratio mass spectrometer at the Stable Isotope Biogeochemistry Laboratory (Durham University). Detail on corrections and standards used is reported in Supplementary Table S1.

Strontium isotope analysis was conducted at the Northern Centre for Trace Element Analysis (Durham University) using a ThermoFisher Neptune Multi-Collector Inductively Coupled Plasma Mass Spectrometer (MC-ICP-MS). Prior to analysis, dental enamel was mechanically cleaned of dentine and particulates using a dental drill and diamond burr. Strontium was purified prior to analysis using standard column chemistry methods (Charlier et al. 2006) involving sample dissolution in 3N HNO₃ and running of solution through Sr Spec resin. Strontium ratios were normalized using repeated measurements of the NBS 987 standard (⁸⁷Sr/⁸⁶Sr=0.710240). Procedural blanks were analyzed alongside the sample to ensure lack of contamination.

Strontium isotope results were interpreted in light of baseline bioavailable/geological isotope work conducted in both New Zealand and the UK (Duxfield et al., in review; Evans et al. 2010). For visualization purposes, hair isotope values were corrected for the known offset between keratin and collagen $\delta^{15}\text{N}$ and $\delta^{13}\text{C}$. The magnitude of this offset is, unfortunately, not

well understood and does not appear to be systematic. Some studies have shown that hair keratin $\delta^{15}\text{N}$ values are depleted by only 1‰ relative to bone collagen (e.g., O’Connell et al. 2001), while controlled-feeding studies (Deniro and Epstein 1981; Tieszen and Fagre 1993) and archaeological studies (e.g., Jørkov and Gröcke 2017) estimate it to be 2–3‰. In this study we use 2‰ as a conservative estimate of $\delta^{15}\text{N}$ offset and correct for this to compare bone and hair values. We follow O’Connell et al. (2001) and use an offset of 1.4‰ for $\delta^{13}\text{C}$ values.

3. Results

3.1. Skeletal analysis

The sex of B21 was assessed as a probable male, and age at death was estimated to be middle adult (35–49 years), which is consistent with the death certificate associated with this burial. Stature was estimated to be 163.9 ± 3.87 cm, although it should be noted that as the in situ measurement of the left femur was an estimate only, the margin of error is likely larger. Muscle attachment sites were extremely robust, particularly in the upper limb. Skeletal pathology and isotopic findings are outlined in the following sections.

3.1.1. Paleopathological analysis

3.1.1a. Dental pathology

The dentition for B21 included a complete mandible missing two teeth postmortem (33 and 47) and a partial maxilla that consisted of the alveolar bone and corresponding teeth from the posterior right (spanning teeth 18–15) quadrant and an almost complete left quadrant (spanning teeth 22–28). Three loose teeth from the anterior maxilla (13, 12, 11) were also recovered. The extent of tooth wear was relatively mild in the posterior dentition (Smith grades 2–3). The heaviest wear was present on the mesial half of the right mandibular canine and the distal half of the right lateral incisor, and corresponding wear was observed on the right lateral

—1
—0
—+1



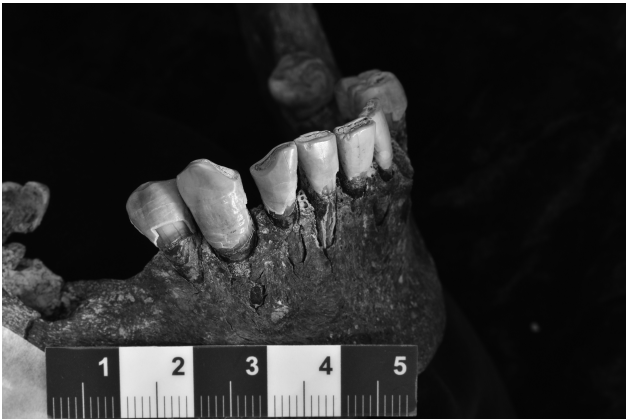

Figure 4. Mandible of B21 showing wear facets on the distal surface of the right lateral incisor and mesial surface of the right canine (pipe facet) as well as multiple episodes of LEH in the right canine and first premolar.

maxillary incisor. The wear pattern on these teeth is indicative of the repetitive use of a clay pipe resulting in a classic “pipe facet” (Fig. 4). The relatively mild wear of the posterior dentition for a middle-aged adult indicates that B21’s diet was reasonably soft and non-abrasive. The heavier wear of anterior teeth may be a result of the preferential use of these teeth for masticating food because of the loss of a number of the mandibular molars and two premolars (25 and 45). Antemortem tooth loss (AMTL) was observed for six teeth (23, 25, 36, 37, 45, 46). The alveolar bone around the sockets of these teeth had completely remodeled, indicating the teeth were lost sometime before B21’s death. There was some mesial shifting of the mandibular third molars and right posterior maxillary teeth, suggesting some of the tooth loss may have occurred earlier in life.

A cementoenamel junction (CEJ) carious lesion (tooth 28), a pit-and-fissure carious lesion (tooth 38), two massive caries (teeth 24 and 48), and a possible interproximal carious lesion (tooth 12) were observed. Alveolar recession, possibly representing periodontal disease, was observed in the maxilla, and the exposure of the tooth root was likely responsible for the observed CEJ caries on tooth 28. LEH was observed on six anterior teeth (13, 12, 11, 43, 42, 32), and all but two of these teeth (12 and 11) displayed at least two hypoplastic lines (Fig 4). The estimated age of the formation of the LEH was between two and six years (Cares Henriquez and Oxenham 2019).

The presence of enamel stones in the pulp chambers of the maxillary (Fig. 5a) and mandibular (Fig. 5b) molars precluded assessment of changes related to vitamin D deficiency here. Pulp stones are most likely to be found in molars, more often maxillary than mandibular. Etiology is unknown, but a number of different causes are mentioned in reviews, including long-standing irritation of the tooth pulp due to decay or excessive wear (Goga et al. 2008; Jannati et al. 2019; Vibhute et al. 2016),



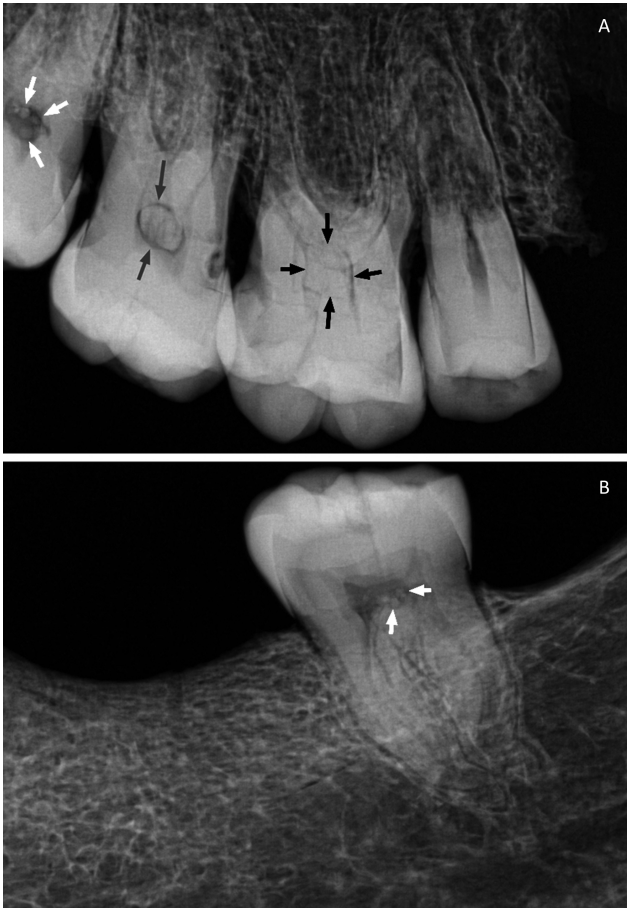

Figure 5. (A) Periapical lateral radiograph of right maxillary quadrant (teeth 15–18). A large central pulp stone is present in tooth 17 (gray arrows), numerous small pulp stones in tooth 18 (white arrows), and almost complete stenosis of the pulp chamber in tooth 16 (black arrows). (B) Medial view of left mandibular quadrant. Only tooth 38 remains, and numerous small pulp stones are evident (white arrows).

and systemic diseases, in particular cardiovascular disease (Bains et al. 2014; Edds et al. 2005; Khojastepour et al. 2013). There is also a single report linking hypervitaminosis D to pulp stone formation (Giunta 1998).

3.1.1b. Cranial pathology

The endocranial surface of the frontal and parietal bones exhibited several clusters of small, circular lytic lesions along the sagittal sulcus and concentrated on the left and right margins of the parietals just posterior to the coronal suture. The affected regions also exhibited fine, clustered vascular impressions radiating out from the lytic foci. Radiography revealed multiple radiolucent foci on the endocranial frontal and anterior left and right parietals. Those clustered around the sagittal sulcus have the appearance of arachnoid granulations, a normal anatomical variation. However, there is a cluster of lesions on the right aspect along the meningeal groove that are larger and are more irregular in appearance. Two of these foci have partially coalesced and have blood

-1—
0—
+1—

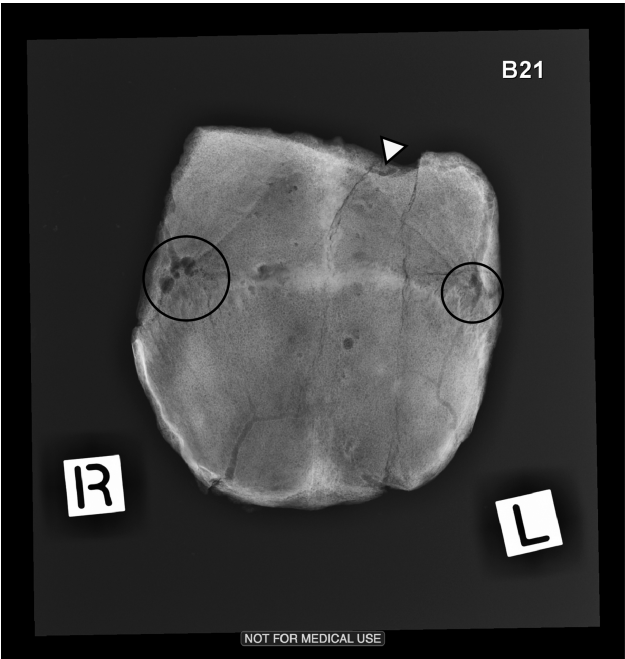

Figure 6. Radiograph (*inferior view*) of the endocranial surface of the frontal and parietal bones of B21 showing lytic foci (*black circles*).

vessel impressions (appreciated macroscopically) radiating outward. There is a similar region of radiolucency on the corresponding left side. A single lytic focus with a “tunnel” appearance is visible within the trabeculae in the anterior one-third of the left parietal (Fig. 6). This lesion is also macroscopically visible within a postmortem break.

3.1.1c. Postcranial pathology

All skeletal elements are extremely light and porous, particularly in the axial region. Radiographs of a lower thoracic vertebra and the left and right metacarpals and metatarsals reveal extremely low trabecular density and paper-thin cortices (osteopenia). No lytic or proliferative lesions are present in the vertebral column, but the preservation of most vertebral bodies was too poor for macroscopic analysis.

The left os coxa exhibited evidence of a long-standing destructive process in the acetabulum. Well-remodeled lytic activity is present on the superior two-thirds of the margins of the acetabulum. Radiography revealed extensive underlying sclerosis in this region (Fig. 7). CT imaging revealed several lytic foci in the trabeculae of the ischium posteromedial to the acetabulum (Fig. 8/Online Animated Fig. 8). The right os coxa exhibits milder, remodeled lytic activity on the superior one-fourth of the margins of the acetabulum, and radiographs revealed some sclerosis in this region, but all changes are less extreme than on the left side. CT scans of the right os coxa did not reveal any additional lesions.



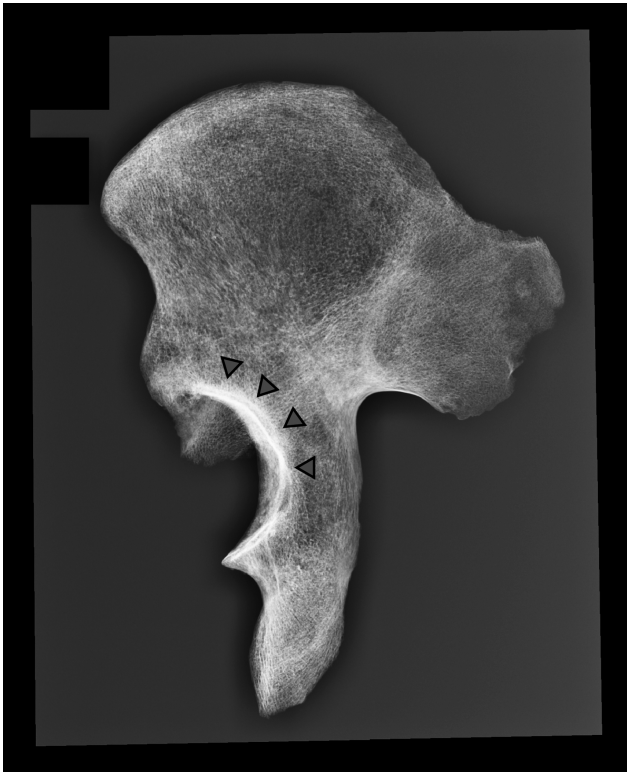

Figure 7. Radiograph (*lateral view*) of the left ilium and ischium showing sclerosis of the margins of the acetabulum (*gray arrows*).

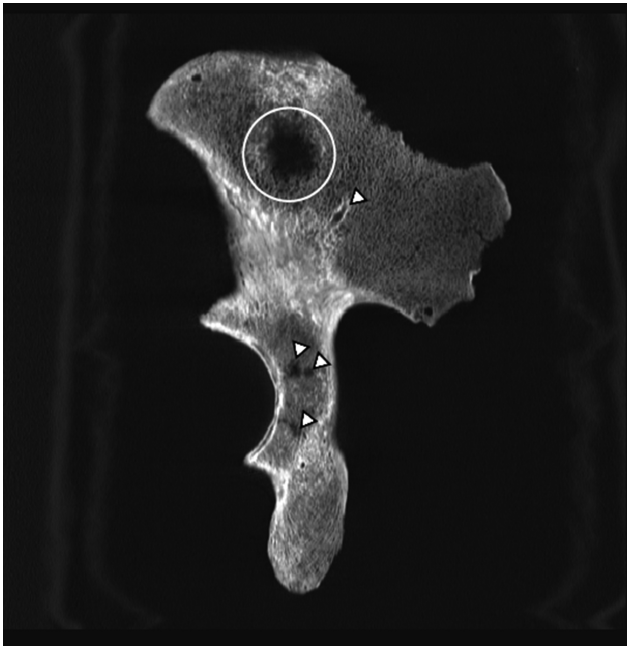

Figure 8. CT scan (*lateral view*) of the left ilium and ischium showing lytic foci (*white arrows*). The large radiolucent focus on the iliac blade (*white circle*) is an artifact of the CT slice and not pathological.

The left femur is complete, but the distal one-third is too fragmentary to record macroscopic pathology in this region. Multiple unremodeled lytic foci, ranging from 3 to 6 mm in diameter, are present macroscopically on the greater and lesser trochanters, both of

—-1
—0
—+1

Figure 9. Posterior aspect of the proximal left femur showing localized regions of lytic activity along the greater and lesser trochanters (white arrowheads). The region demarcated by the white circle is postmortem damage, but lytic “tunneling” is also visible within the trabeculae here.



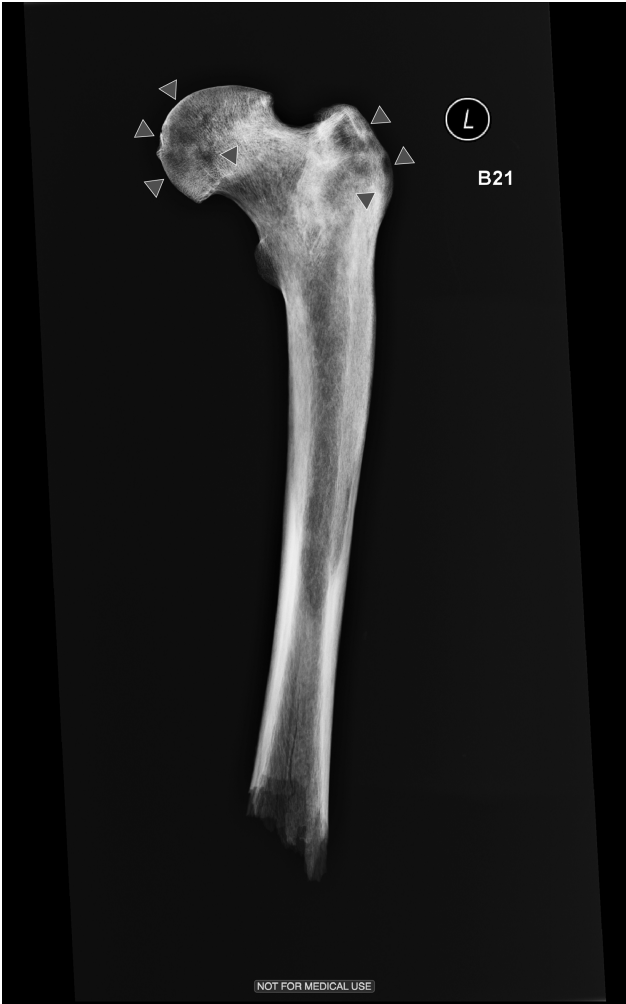

Figure 10. Radiograph (posterior view) of the left femur showing extensive lytic activity in the head and trochanters (gray arrowheads).

which also exhibit patchy deposition of active subperiosteal new bone on the surfaces (Fig. 9). Radiography revealed that the surface lesions are representative of a much more extensive lytic process affecting the trabeculae of the head and trochanters (Fig. 10). CT imaging characterized these lesions in greater detail as multiple large ovoid foci in the greater and lesser trochanters, the largest of which is $\sim 25 \times 30$ mm, with extensive but less clearly demarcated lytic activity affecting the trabeculae of the head and neck (Fig. 11/ Online Animated Fig. 11). The right femur did not exhibit any obvious pathology, but the proximal one-fourth was incomplete and fragmentary.

The hands and feet were macroscopically unremarkable other than extremely thin cortices apparent in regions with postmortem damage. However, radiographs revealed multiple pinpoint radiodense foci within the trabeculae of the left and right carpals and metacarpals. In the right second and third metacarpals these pinpoint radiodense foci affect both the trabeculae and the cortex. The first and second proximal phalanges of the right foot each exhibit a single radiodense focus within the trabeculae of the distal metaphyses. These have the appearance of enostoses (cortical bone present within the trabeculae). Enostoses are typically an asymptomatic, incidental clinical finding (Greenspan 1995).

3.2. Isotopic analysis

Strontium isotope analysis of B21 ($^{87}\text{Sr}/^{86}\text{Sr}=0.70925$) shows that he did not spend his childhood in Milton ($^{87}\text{Sr}/^{86}\text{Sr}$ of 0.70800–0.70900; Duxfield et al., in

-1—
0—
+1—



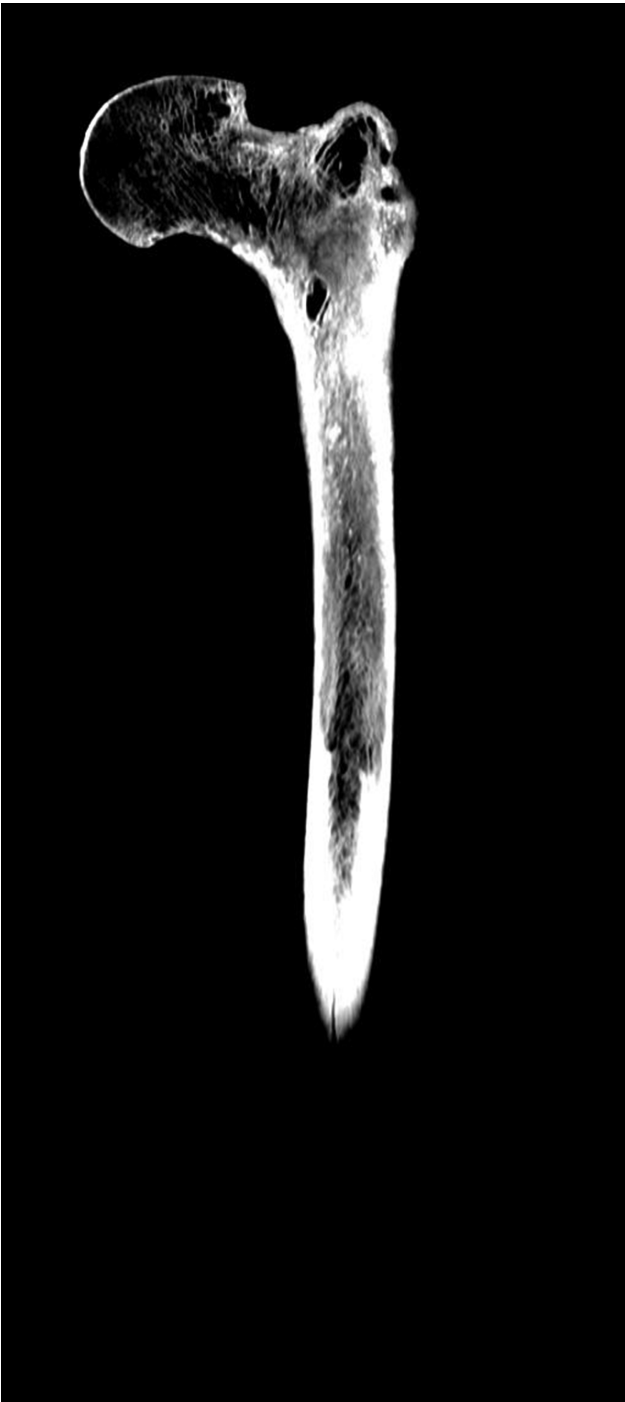

Figure 11. CT scan (*posterior view*) of the left femur showing lytic foci in greater detail.

review). His enamel strontium ratio is consistent with origins in the greater London area (0.709–0.710), where we know B21 resided prior to immigration to New Zealand (Fig. 12).

Carbon and nitrogen isotope results from incrementally sampled dentine, bulk sampled bone, and sectioned hair are given in Figure 13 and in full in

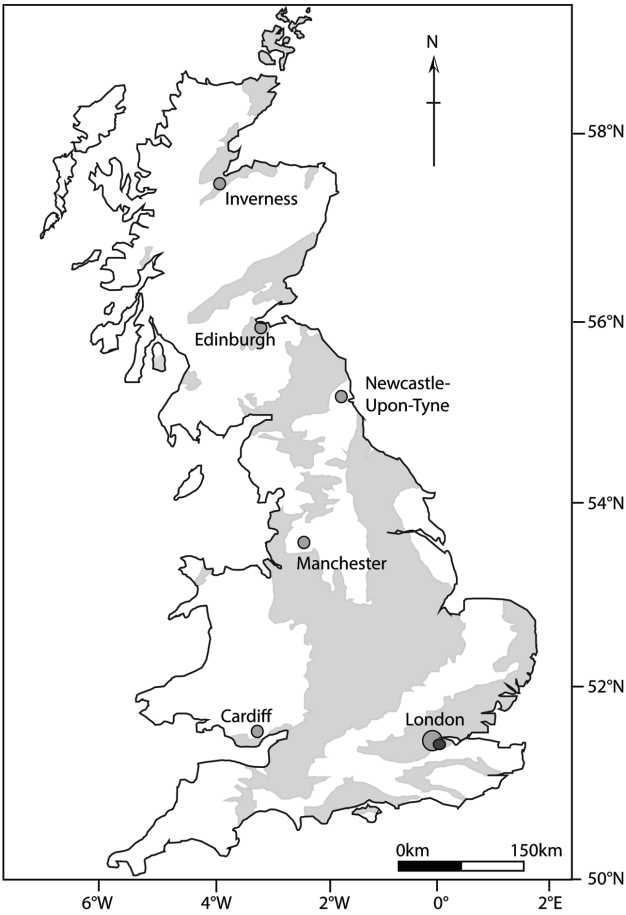

Figure 12. Possible areas of origin for B21 based on strontium isotope results (*shaded gray areas*). Dark gray circle marks the area of greater London, where historical evidence suggests B21 hailed from. Map adapted from Evans et al. (2010:Fig. 1b).

Supplementary Table S1. Dentine values gradually decline from the start of tooth formation, but by five years of age values have stabilized around 12‰ ($\delta^{15}\text{N}$) and -19.5‰ ($\delta^{13}\text{C}$). Bone collagen values, broadly speaking representing adult diet (Fahy et al. 2017), are almost 2‰ lower than dentinal values. Finally, hair isotopic values (corrected for the hair-collagen offset) return to slightly higher/more positive $\delta^{13}\text{C}$ and $\delta^{15}\text{N}$ values closer to time of death.

4. Discussion

4.1. Differential diagnosis: Reconciling paleopathology with cause of death

B21 exhibits evidence of a systemic and primary osteolytic condition. Remodeling of the acetabuli suggests a long-standing process in play at least several months prior to death. Active lytic lesions in the left proximal femur, interior of the left ischium, and calvarium

—1
—0
—+1

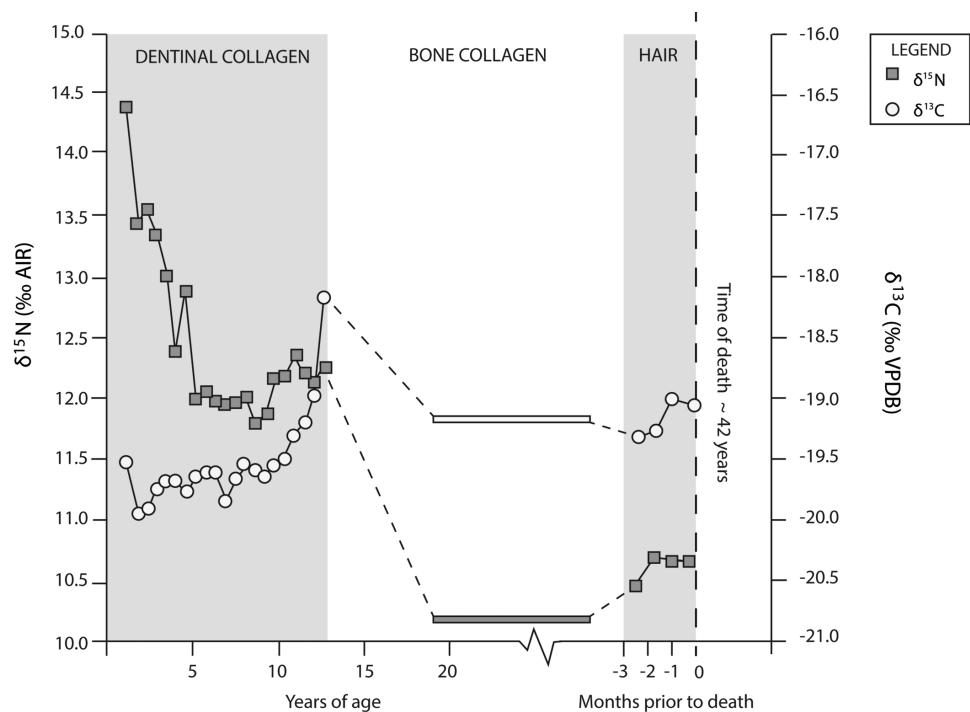

Figure 13. Changes in $\delta^{15}\text{N}$ (primary axis, squares) and $\delta^{13}\text{C}$ (secondary axis, circles) values within and between B21's tissues, representing dietary change during life. Here bone collagen values (long rectangles) are arbitrarily assigned an “adult” age and do not necessarily represent the exact time period given on the x axis. Hair values have been corrected to control for the collagen-keratin offset.

indicate that this process was ongoing at the time of death. The location of these lesions in trabecular-rich regions and at synovial joints suggests a hematogenous route of dissemination. There are several conditions, both infectious and non-infectious, that could result in a similar suite of skeletal lesions. These are summarized in Table 2 and briefly discussed below in the context of the death certificate and biographical details of this individual.

4.1a. *Brucellosis*

Brucellosis is a chronic bacterial infection caused by organisms within the genus *Brucella*. The majority of human infections are zoonotic diseases transmitted by livestock, and it is endemic in New Zealand (New Zealand Ministry of Health 2012). Skeletal involvement is variable according to species, but the prevalence can be as high as 70% (Jaffe 1972; Ortner 2003). Like tuberculosis, brucellosis has a hematogenous route of dissemination, and lesions typically occur in highly vascularized skeletal regions such as the vertebral bodies and synovial joints (Jaffe 1972; Ortner 2003). However, unlike tuberculosis, the skeletal lesions of brucellosis consist of a small, central, and clearly demarcated lytic focus with marginal bony proliferation (Resnick and Niwayama 1995a). All the lesions recorded in B21 consisted of primary lytic lesions with

no marginal proliferative activity other than sclerosis on the left acetabulum, which appears to be an artifact of the remodeling process. A thin layer of subperiosteal new bone was present across the greater trochanter of the left femur, but this was not clearly associated with the primary lytic lesions present here. Furthermore, this condition is less aggressive than secondary tuberculosis and very rarely fatal, which is inconsistent with the documentary evidence of this individual's final illness and the active nature of most of the skeletal lesions in B21 (Doganay and Aygen 2003).

4.1b. *Treponematoses*

Treponematoses describe a group of diseases caused by subspecies of the bacteria *Treponema pallidum*. Of these, three species (*T. pallidum pallidum*, *T. pallidum pertenue*, and *T. pallidum endemicum*) can cause diagnostic skeletal lesions in their final (tertiary) stage, which typically occurs many years following infection (Resnick and Niwayama 1995a). There is considerable difficulty in differentiating the treponematoses by skeletal lesions alone, as the diagnostic tertiary manifestations of all three consist of proliferative periostitis surrounding central lytic foci (gummatous lesion), predominantly affecting regions with little overlying soft tissue (e.g., cranial vault, shins, and forearms) (Buckley and Dias 2002; Resnick and Niwayama

-1—
0—
+1—

Table 2. Summary of pathological conditions included in the differential diagnosis for B21.

Disease	Clinical Characteristics	Skeletal Lesions?	Consistent with Skeletal Evidence from B21?	Consistent with Documentary Evidence?	References
Brucellosis	Chronic bacterial infection with hematogenous route of dissemination	Yes (variable prevalence): small, circular lytic lesions with marginal osteophytes. Vertebral column most commonly affected.	No: lesions are primary lytic, vertebral column not affected.	No: not associated with hemoptysis, rarely fatal.	Jaffe 1972; Ortner 2003; Resnick and Niwayama 1995a
Treponematoses	Chronic bacterial infection caused by organisms in the genus <i>Treponema</i>	Yes (later stages): mixed osteolytic/osteoblastic lesions, proliferative periostitis	No: no proliferative periostitis, lesions were primary osteolytic.	No: not associated with hemoptysis.	Buckley and Dias 2002; Resnick and Niwayama 1995a
Metastatic cancer	Result of vascular dissemination of malignant cells from a primary site (e.g., lungs, prostate, breast)	Yes (common): small, circular primary lytic lesions throughout the axial skeleton; widespread yielding a “Swiss cheese” appearance	No: lesions are variable in size (some >5 mm across) and regionally confined.	Possibly: hemoptysis can be a complication of lung cancer.	Grauer 2019; Ortner 2003; Resnick and Niwayama 1995b
Malignant melanoma	Primary malignancy of plasma cells	Yes (common): as above	No: as above	No: not associated with hemoptysis.	Giuliani et al. 2006; Grauer 2019; Ortner 2003
Sarcoidosis	Chronic granulomatous disease of unknown etiology	Yes (rare): can result in diffuse osteolytic lesions in the vertebral column, hands, and feet	No: osteolytic lesions are clearly demarcated, vertebral column not affected.	Conflicting: hemoptysis is a possible complication of pulmonary sarcoidosis, but disease is chronic and rarely fatal.	Resnick and Niwayama 1995c; Sparks et al. 2014; Israel and Ostrow 1969; Wollschlager and Khan 1984
Tuberculosis (TB)	Infectious granulomatous disease	Yes (rare): primary osteolytic lesions of variable size in vertebral column, synovial joints, and/or other trabeculae-dense regions	Yes: multiple primary osteolytic lesions in the endocranial skull, hips, and left femur.	Yes: hemoptysis is a well-documented sign of secondary pulmonary TB; condition is nearly always fatal without antimicrobial therapy, but death may take months or years.	Jaffe 1972; Resnick and Niwayama 1995a; Tuli 2016

1995a). However, venereal syphilis (*T. pallidum pallidum*) is the pathogen most likely to have caused treponematoses in colonial New Zealand (Woodward and Blakely 2014). Given the primary lytic nature of the lesions exhibited by B21, the lack of proliferative periostitis, and absence of ectocranial caries sicca lesions, it is unlikely that the skeletal changes exhibited by this individual represent tertiary treponematoses.

4.1c. Malignancy (metastatic cancer, malignant melanoma)

Although most primary bone cancers (e.g., osteosarcoma) are proliferative, there are several malignant conditions that can result in lytic skeletal changes. Metastatic cancer, particularly breast and lung cancer, can result in widespread, circular lytic lesions throughout the axial skeleton and in the proximal metaphyses of the femora and humeri (Ortner 2003; Resnick and Niwayama 1995b). Multiple myeloma, a malignancy of plasma cells, results in a similar pattern of numerous, small (5 mm to 2 cm in diameter)

destructive lesions throughout the axial skeleton (Giuliani et al. 2006; Grauer 2019). Both disease processes result in dense and widespread clusters of lesions resulting in a “punched out” or “Swiss cheese” appearance (Ortner 2003). This is not consistent with the lytic lesions exhibited by B21, several of which were well over 2 cm in diameter and restricted to the endocranial skull, hip, and proximal femur.

4.1d. Sarcoidosis

Sarcoidosis, like tuberculosis, is a granulomatous disease (Resnick and Niwayama 1995c). The etiology is unknown, but an autoimmune component has been suspected (Chen and Moller 2015). Multiple organ systems, including bone and lungs, can be affected. Chronic respiratory failure is not uncommon, and hemoptysis can occur (Israel and Ostrow 1969; Wollschlager and Khan 1984). However, unlike in tuberculosis, the granulomas of sarcoidosis do not have a necrotic center and do not result in clearly demarcated osteolytic foci (Resnick and Niwayama 1995c).

—1
—0
—+1

Skeletal lesions are rare, occurring in approximately 5% of cases, and are primarily confined to the hands and vertebral column (Resnick and Niwayama 1995c; Sparks et al. 2014). These consist of diffuse osteolytic activity that gives the trabeculae a characteristic “latticework” appearance (Resnick and Niwayama 1995c). This condition is chronic, slow progressing, and very rarely associated with fatal complications (Resnick and Niwayama 1995c). These characteristics are inconsistent with the skeletal lesions present in B21.

4.1e. Tuberculosis

Considering the above, the skeletal lesions manifested by B21 are most consistent with disseminated secondary tuberculosis (section 1.1). These are lytic, of variable size, and originate in the oxygen-rich trabeculae of the axial skeleton. The clearly demarcated, primary lytic foci on the endocranial calvarium, destruction of the left acetabulum, and large, ovoid primary lytic lesions in the proximal left femur are all characteristic features of skeletal tuberculosis (Jaffe 1972; Resnick and Niwayama 1995a; Tuli 2016). This diagnosis is supported by the death certificate and biography of B21, which describe death by hemoptysis after an invalid period of approximately a year. When the documentary and skeletal evidence are considered together, it appears that B21 suffered from active secondary pulmonary tuberculosis as well as disseminated skeletal infection. Other organ systems also may have been affected.

4.2. The life course of B21

The examination of the various tissues from this individual have revealed evidence of his life course from infancy to death. Knowing the identity and presumed cause of death of an individual is unusual in bioarchaeology, and the preservation of skeletal, dental, and hair tissues provides a range of evidence that is unique outside of mummy studies. The following sections offer interpretation of the observations from these tissues to construct an integrated case study of life and death.

4.2a. The story from the isotopes

Strontium isotope evidence is consistent with historical records of B21’s place of origin being in the greater London area. We note, however, that were this an unnamed individual we could not identify place of origin with anywhere near this kind of precision. His values align with multiple regions, including Somerset, the Midlands, East Anglia, northeast England, and Orkney (Evans et al. 2010). Carbon and nitrogen isotope evidence (Fig. 13) suggests B21 experienced dietary change through their lifetime. Early life decreases in both nitrogen and carbon isotope values are likely

related to the weaning process, with the point at which carbon isotope values stabilize likely representing the completion of the weaning process (at around 20 months of age). However, the individual clearly experienced dietary variation throughout childhood, with nitrogen isotope values continuing to decrease until five years of age. During adolescence (around 10–12 years) carbon isotope values increase by around 1‰, while nitrogen isotope values remain stable, perhaps indicating greater C4 plant input or low-trophic-level marine foods during this period of his life.

Bone $\delta^{15}\text{N}$ values around 2‰ lower than dentinal values potentially represent a decrease in dietary intake of meat during adulthood, coinciding with immigration to New Zealand. However, isotopic baseline studies in the UK suggest that nineteenth-century London populations in particular had elevated $\delta^{15}\text{N}$ values relative to other places not because of greater meat intake but because of agricultural practices such as growing on salt marshes and/or centuries of manuring pastoral land (e.g., Beaumont et al. 2013a; Treasure et al. 2016). In reality the difference between bone and dentine values likely reflects a combination of dietary change and differences in agricultural practices in the new colony.

The hair of this individual has higher $\delta^{15}\text{N}$ values and more positive $\delta^{13}\text{C}$ values than bone (once a correction for the hair-collagen offset has been applied). This change could reflect slightly increased meat consumption close to time of death. However, knowing the medical history of this individual, it is possible that these increasing values reflect physiological stress close to time of death (per D’Ortenzio et al. 2015). Catabolism of the body’s tissues to meet energy requirements during times of stress can result in further isotopic fractionation as the body effectively consumes its own tissues (Fuller et al. 2005; Mekota et al. 2006). This raises $\delta^{15}\text{N}$ values and may either raise or lower $\delta^{13}\text{C}$ values depending on which of the body’s tissues are consumed. We acknowledge that the change in isotopic values close to time of death is not significant (only 0.5‰), but it may hint at changing conditions close to death.

Controlled feeding experiments (e.g., Warinner and Tuross 2009) and clinical studies involving patients with anorexia (Mekota et al. 2006) generally agree that wasting or nutritional stress must be severe to affect isotopic values of tissues. If the rise in nitrogen isotopic values in hair is related to disease, this may reflect the increasingly debilitating nature of the disease that eventually resulted in B21’s death. Alternatively, it may reflect attempts to increase strength close to the end of life by changing diet. Medical texts of the time recommended overfeeding or use of meat extract to combat the disease (Barnes 1995; Finlay 1992; Riva 2015).

4.2b. *His life course from oral health evidence*

The high number of LEH defects in the dentition of B21 indicates that between two and six years of age he experienced periods of physiological stress that interrupted the development of his enamel. Linear hypoplastic enamel defects are considered non-specific lesions, as they may develop for a number of reasons, including systemic stress (e.g., malnutrition or illness), trauma, or exposure to toxins (cf. Kinaston et al. 2019). The earliest estimated age for LEH development in B21's dentition (two years), close to the time of weaning cessation, is also identified isotopically. This may indicate that he underwent some type of systemic stress associated with the weaning process, an especially vulnerable time in a child's life (Katzenberg et al. 1996). The multiple LEH lesions observed suggest that B21 experienced subsequent periods of physiological stress during his childhood in England but, importantly, was resilient enough to survive these early insults and live into adulthood (Wood et al. 1992).

Assessments of tooth wear and oral conditions can provide contextual information regarding diet, oral health, lifestyle factors, physiological stress, and fertility (Hillson 1996). The high number of carious lesions, AMTL of his posterior teeth, and the presence of periodontal disease and a possible alveolar lesion indicate that B21 had poor oral health and would likely have experienced pain, discomfort, and halitosis, potentially from a young age. Diets high in refined carbohydrates are associated with caries formation because they reduce the pH of plaque biofilm, resulting in a proliferation of acid-producing and acid-tolerant bacteria that lead to the demineralization of the tooth enamel (Marsh 2010; Zaura and Ten Cate 2015). His apparently soft, non-abrasive diet, as suggested from the mild posterior tooth wear, would likely have consisted of flour-based foods (damper or gruel), meat, canned foods such as sardines, and fresh fruits and vegetables when they were available, and these observations support those of the isotope analyses (Leach 2010).

4.3. The final months of life: Ground-truthing the historical documentation with physical evidence

This integrated osteobiography of B21 has shown that physical evidence is essential for ground-truthing historical medical records. Prior to modern diagnostic techniques, "pneumonic phthisis haemorrhage" could have encompassed a number of other respiratory diseases, including pulmonary sarcoidosis and lung cancer (see section 4.1). The precise etiology of the documented symptoms of B21 could not be known without supporting physical evidence of a specific disease process. In this case, the strong skeletal evidence

of extrapulmonary tuberculosis supports the historical documentation of the pulmonary form of the disease. Conversely, the remains in B21 do not provide evidence of pulmonary infection. Pulmonary tuberculosis is notoriously difficult to diagnosis in human skeletal remains, and most of the lesions consist of non-specific changes such as islands of subperiosteal new bone on the visceral surface of the ribs (Kelley and Micozzi 1984; Santos and Roberts 2006), which were not observed in B21's remains. When the historical documentation is considered in tandem with the skeletal evidence, a diagnosis of aggressive pulmonary tuberculosis that had disseminated from the lungs is supported.

A number of other skeletal features indirectly support the identification of B21 and are consistent with the recorded history of his life and final illness. Pronounced muscle attachments in the upper limbs, for example, are suggestive of a history of strenuous manual labor, although it should be noted that the relationship between enthesal morphology and activity has not yet been experimentally established. Historical evidence suggests that B21 was a goldminer from 1856 to 1862, first in Australia and then in Otago, before working as a laborer in Milton until 1872. However, the apparent osteopenia present throughout the skeleton is consistent with the known period of invalidism lasting a year prior to his death. Reduced bone mineral density is a known consequence of inactivity due to illness or disability and can occur in as little as 17 weeks (Alexandre and Vico 2011; Takata and Yasui 2001). Higher $\delta^{15}\text{N}$ values close to time of death may also support the interpretation of a period of invalidism close to death. It is possible these values relate to a catabolism of muscle tissue prior to death or a period of increased meat intake as part of palliative care.

4.4. The bioarchaeology of care: What can B21 can tell us about colonial Otago?

The bioarchaeology of care model uses a four-step process to conceptualize the lived experience of an archaeological individual with skeletal evidence of severe pathology ("Index of Care" [IoC]; Tilley and Cameron 2014). This index is extensive and was designed to be used as a primary methodology in biosocial archaeology. However, we have chosen to use the four-step fundamentals of the IoC as a framework in which to discuss our findings, rather than apply the full IoC process outlined in Tilley and Cameron (2014).

The first step in creating an IoC entails identifying the pathological condition(s) the individual suffered from and documentation of the sociocultural and environmental context in which the individual lived ("lifeways context"). As discussed above, the

—1
—0
—+1

paleopathological findings, combined with the documentary evidence of cause of death, support a probable diagnosis of disseminated secondary tuberculosis with both pulmonary and skeletal involvement. This individual lived in a relatively isolated rural, frontier environment with few medical resources other than the basic services of a general medical practitioner. Dietary isotopic evidence of the assemblage indicates that these individuals were eating a diet focused on farmed crops and animals but supplemented extensively with freshwater fish and waterfowl, perhaps due to the scarcity of farmed resources at this early stage of New Zealand pastoralism (King et al., in review).

The second step in the BoC model involves identifying the clinical impact of the disease, its functional consequences, and whether or not the individual would have required care. It is difficult to determine from skeletal lesions alone what the functional impact of disease may have been, since the individual's experience of disability is tied to both his subjective experience of pain and discomfort and the expectations imposed on him by society. However, in the case of B21 we know that his experience of his disease was severe enough that he was unable to work for the year prior to his death. Although the skeletal evidence cannot give us direct information on the functional impact of his disease, the extensive lytic lesions in the left femur and hip would have been painful and possibly immobilizing (Tuli 2016). Clinical literature on secondary tuberculosis indicates that he would have suffered from chronic fevers and increased susceptibility to opportunistic infections (Bezuidenhout and Schneider 2009; Maher 2009). Secondary tuberculosis can result in cachexia (“wasting”) due to nutrient malabsorption, loss of appetite, and altered metabolism (Schwenk and Macallan 2000). This in turn induces a chronic catabolic state wherein the body begins to draw on its own tissues to survive. Isotopic analysis of B21's hair suggests that catabolism may have been in effect in the months prior to his death.

The third step involves identifying the care likely to have been required by the individual. Again, it is known from documentary evidence that he was too unwell to work for many months prior to his death, which gives us some clues to the extremity of his disease-related disability. At some stage he would have had required assistance with mobility, hygiene, and feeding, possibly including special preparation of high-calorie, easily digested foods. Nineteenth-century Western medicine often prescribed opiates such as laudanum to manage the pertussis from pulmonary TB (Lomax 1973). These drugs are associated with their own functional impacts, such as cognitive impairment and respiratory depression (Brunton et al. 2018). The duration of time for which B21 would have required

care cannot be determined with certainty, but it is likely that some form of care would have been required once he was unable to work and that the intensity of care would have increased progressively until his death in July 1873.

The final portion of the BoC model considers the individual and social implications of the care provided to the suffering person. In nineteenth-century New Zealand there was no formal social welfare or health-care system, although the 1862 Hospital Ordinance did allow for the establishment of hospitals that were managed by committees of subscribers, with each subscriber having the ability to recommend two people for charitable aid (Angus 1984; Garland 2012). More common, and in keeping with the nineteenth-century ideology of self-help in terms of health care, was the establishment of various “friendly societies,” which acted both as a source of community security and identity and as private insurance providers. These societies included the Ancient Order of Foresters, the Manchester Unity Independent Order of Oddfellows, and the Good Templars. In Milton, the Court Bruce of the AOF was established in about 1865, and for a regular weekly contribution of one shilling members were eligible for £1 per week financial support should they be unable to work, while £20 would be paid toward funeral expenses in case of death (*Bruce Herald* 14 August 1872; Carlyon 2001). B21 was a long-standing member of Court Bruce of the AOF and, as discussed above, was financially supported by them for the last 11 months of his life. The Foresters also paid for his funeral, and then raised funds to help his widow pay off a remaining debt on the family house (*Bruce Herald* 11 February 1873, 10 October 1873). B21's interment in a coffin that included all of the customary trappings of the day, including ornate detailing, a painted name plate, and iron handles, shows that despite his long-term incapacitation he was given the dignity of a traditional burial with full honors through the agency of the AOF (*Bruce Herald* 11 February 1873). This is not a lone case of the influence of the AOF in the St. John's burial ground, as the graves of the surgeon and secretary of the Court Bruce were also both identified during the 2016 excavations (Findlay et al. 2016; Petchey et al. 2017). Petchey et al. (2018:56) have also raised the possibility of AOF involvement in the care of two individuals from the Cromwell Cemetery. The AOF was the first friendly society to be established at Cromwell, and Forester-funded funerals give us further information about the regionwide extent of this form of community care.

Although Milton in the 1870s was a relatively isolated frontier community, the osteological and documentary evidence of B21's final illness show that the population was, at least to some extent, characterized

by interdependence rather than individualism. Support from both within and outside the nuclear family was available to the invalid in the community. Despite his disease state, B21 was effectively cared for both before and after death by a social support network that he belonged to and had been established for just this type of situation. Despite the lack of formal government-funded social support, the society of the time had evolved systems and networks to support those who made the choice (and, importantly, had the means) to belong.

5. Conclusions

In this integrated case study of the life course of B21 we have demonstrated that this approach, which interprets multi-tissue life course findings and documentary evidence, can be particularly powerful when placed within the wider biosocial context of the community and time period. These data have also grounded the documentary evidence of his life and death, offering a rare opportunity to gain biological insights into the experiences of a single individual living in a time of social and biological change in New Zealand's colonial history, which resonates with other similar colonization events throughout the globe.

A colloquial approach for describing the life course of an archaeological individual has been advocated as a way of making bioarchaeological inquiry more accessible to the general audience (Boutin 2016). This is attempted here by way of conclusion:

This man began his life in London. His early life experiences involved periods of stress, both related to weaning and in later childhood. He experienced dietary change as he moved from a well-established agricultural society to the colonies, where farmed meat sources were supplemented with wild fish and game. He suffered from prolonged and severe dental health issues that would have likely caused him constant pain and discomfort. Like many of his time, he indulged in the habit of tobacco smoking. He used his body to provide for his wife and large family, working as a manual laborer, first in the pursuit of riches in the goldfields of Australia and Otago and then as laborer after the dream of gold was lost. At some point in the last few years of his life he contracted a disease that ultimately left him debilitated to such an extent that he could not support his family. His descent into death was prolonged, painful, and distressing. Fortunately, his good works in the community and foresight of joining the friendly societies

meant that he could go to his rest in the knowledge that his family would be provided for after his death.

Acknowledgments

We would like to thank the descendants of B21 for graciously allowing us to share part of his story, the members of the TP 60 project for their work in preserving the history of Tokomairiro/Milton, Jo Young of Pacific Radiology for her assistance with CT scans, and our anonymous reviewers for their comments. This work was funded by a Marsden Fund Grant awarded to HB and PP (18-UOO-028) and a Marsden Fund Fast-Start Grant (17-UOO-149) awarded to CK.

References

- Abter, Elfatih I. M., Orlando Schaening, Ronald L. Barbour, and Larry I. Lutwick. 1995. Tuberculosis in the adult. In *Tuberculosis*, edited by Larry I. Lutwick. Springer, Devon, pp. 54–101.
- Acsádi, Gyorgy, and J. Nemeskéri. 1970. *History of Human Life Span and Mortality*. Akadémiai Kiadó, Budapest.
- Agarwal, Sabrina C. 2016. Bone morphologies and histories: Life course approaches in bioarchaeology. *American Journal of Physical Anthropology* Supplement: Yearbook of Physical Anthropology 159 (S 61):130–149.
- Akhtar, Mohammed, and Hadeel A. Mana. 2004. Pathology of tuberculosis. In *Tuberculosis*, edited by M. Monir Madkour. Springer-Verlag Berlin, Heidelberg, pp. 153–161.
- Alexandre, Christian, and Laurence Vico. 2011. Pathophysiology of bone loss in disuse osteoporosis. *Joint Bone Spine* 78(6): 572–576. DOI: 10.1016/j.jbspin.2011.04.007
- AlQahtani, S. J., M. P. Hector, and H. M. Liversidge. 2010. The London atlas of human tooth development and eruption. *American Journal of Physical Anthropology* 142(3):481–490. DOI:10.1002/ajpa.21258.
- Ambrose, Stanley H., and Lynette Norr. 1993. Experimental evidence for the relationship of the carbon isotope ratios of whole diet and dietary protein to those of bone collagen and carbonate. In *Prehistoric Human Bone*, edited by Joseph B. Lambert and Gisela Grupe. Springer, Berlin, pp. 1–37.
- Angus, John. 1984. *A History of the Otago Hospital Board and Its Predecessors*. The Otago Hospital Board, Dunedin.
- Bains, Sandeep Kumar, Archana Bhatia, Harkanwal Preet Singh, Swati Swagatika Biswal, Shashi Kanth, and Srinivas Nalla. 2014. Prevalence of coronal pulp stones and its relation with systemic disorders in Northern Indian Central Punjabi population. *ISRN Dentistry* 22. DOI: 10.1155/2014/617590.
- Barnes, David S. 1995. *The Making of a Social Disease: Tuberculosis in Nineteenth-Century France*. University of California Press, Berkeley.
- Beaumont, Julia, Jonny Geber, Natasha Powers, Andrew Wilson, Julia Lee-Thorp, and Janet Montgomery. 2013a. Victims and survivors: Stable isotopes used to identify migrants from the Great Irish Famine to 19th century London. *American Journal of Physical Anthropology* 150(1):87–98. DOI: 10.1002/ajpa.22179.

- Beaumont, Julia, Andrew Gledhill, Julia Lee-Thorp, and Janet Montgomery. 2013b. Childhood diet: A closer examination of the evidence from dental tissues using stable isotope analysis of incremental human dentine. *Archaeometry* 55(2):277–295. DOI: 10.1111/j.1475-4754.2012.00682.x.
- Beaumont, Julia, and Janet Montgomery. 2016. The Great Irish Famine: Identifying starvation in the tissues of victims using stable isotope analysis of bone and incremental dentine collagen. *PLoS ONE* 11(8):1–21. DOI: 10.1371/journal.pone.0160065.
- Bentley, R. Alexander. 2006. Strontium isotopes from the earth to the archaeological skeleton: A review. *Journal of Archaeological Method and Theory* 13(3):135–187. DOI: 10.1007/s10816-006-9009-x.
- Bezuidenhout, Juanita, and Johann W. Schneider. 2009. Pathology and pathogenesis of tuberculosis. In *Tuberculosis: A Comprehensive Clinical Reference*, edited by H. Simon Schaaf and Alimuddin Zumla. Elsevier, Amsterdam, pp. 117–132.
- Bos, Kirsten. I., Kelly M. Harkins, Alexander Herbig, Mireia Coscolla, Nico Weber, Iñaki Comas, Stephen A. Forrest, Josephine M. Bryant, Simon R. Harris, Verena J. Schuenemann, Tessa J. Campbell, Kerttu Majander, Alica K. Wilbur, Ricardo A. Guichon, Dawnie L. Wolfe Steadman, Della Collins Cook, Stefan Niemann, Marcel A. Behr, Martin Zumarraga, Ricardo Bastida, Daniel Huson, Kay Nieselt, Douglas Young, Julian Parkhill, Jane E. Buikstra, Sebastien Gagneux, Anne C. Stone, and Johannes Krause. 2014. Pre-Columbian mycobacterial genomes reveal seals as a source of New World human tuberculosis. *Nature* 514:494–497. DOI: 10.1038/nature13591.
- Boutin, Alexis T. 2016. Exploring the social construction of disability: An application of the bioarchaeology of personhood model to a pathological skeleton from ancient Bahrain. *International Journal of Paleopathology* 12:17–28.
- Bruce Herald (Milton, Otago). Various dates.
- Brunton, Laurence L., Randa Hilal-Dandan, and Björn Knollmann, eds. 2018. *Goodman and Gilman's The Pharmacological Basis of Therapeutics*. 13th ed. McGraw-Hill Education, New York.
- Buckley, Hallie R., and George J. Dias. 2002. The distribution of skeletal lesions in treponemal disease: Is the lymphatic system responsible? *International Journal of Osteoarchaeology* 12(3): 178–188. DOI: 10.1002/oa.606.
- Buckley, Hallie R., Nancy Tayles, Siân E. Halcrow, Kasey Robb, and Rodger Fyfe. 2010. The people of Wairau Bar: A re-examination. *Journal of Pacific Archaeology* 1(1):1–20.
- Buikstra, Jane E., and Douglas H. Ubelaker. 1994. *Standards for Data Collection from Human Skeletal Remains*. Arkansas Archaeological Survey, Fayetteville.
- Bunyan, John. 1905 [1680]. *The Life and Death of Mr. Badman*. Cambridge, Cambridge University Press.
- Cares Henriquez, Alejandra, and Marc F. Oxenham. 2019. New distance-based exponential regression method and equations for estimating the chronology of linear enamel hypoplasia (LEH) defects on the anterior dentition. *American Journal of Physical Anthropology* 168(3):510–520.
- Carlyon, Jennifer. 2001. *New Zealand Friendly Societies, 1842–1941*. Ph.D. thesis, University of Auckland, Auckland.
- Cegielski, J. P., and D. N. McMurray. 2004. The relationship between malnutrition and tuberculosis: Evidence from studies in humans and experimental animals. *International Journal of Tuberculosis and Lung Disease* 8(3):286–298.
- Charlier, Bruce L. A., Catherine Ginibre, Daniel Morgan, Geoff M. Nowell, D. G. Pearson, Jon P. Davidson, and Chris Ottley. 2006. Methods for the microsampling and high-precision analysis of strontium and rubidium isotopes at single crystal scale for petrological and geochronological applications. *Chemical Geology* 232(3–4):114–133. DOI: 10.1016/J.CHEMGEO.2006.02.015.
- Chen, Edward S., and David R. Moller. 2015. Etiologies of sarcoidosis. *Clinical Reviews in Allergy & Immunology* 49(1):6–18. DOI: 10.1007/s12016-015-8481-z.
- Davies, J. Muse, and Lalita Ramakrishnan. 2008. “The very pulse of the machine”: The tuberculosis granuloma in action. *Immunity* 28(2):146–148.
- Deniro, Michael J., and Samuel Epstein. 1981. Influence of diet on the distribution of nitrogen isotopes in animals. *Geochimica et Cosmochimica Acta* 45(3):341–351. DOI: 10.1016/0016-7037(81)90244-1.
- DeWitte, Sharon N., and Christopher M. Stojanowski. 2015. The osteological paradox 20 years later: Past perspectives, future directions. *Journal of Archaeological Research* 23(4):397–450. DOI: 10.1007/s10814-015-9084-1.
- Doganay, Mehmet, and Bilgehan Aygen. 2003. Human brucellosis: An overview. *International Journal of Infectious Diseases* 7(3):173–182. DOI: 10.1016/S1201-9712(03)90049-X.
- D’Ortenzio, Lori, Megan Brickley, Henry Schwarcz, and Tracy Prowse. 2015. You are not what you eat during physiological stress: Isotopic evaluation of human hair. *American Journal of Physical Anthropology* 157(3):374–388. DOI: 10.1002/ajpa.22722.
- D’Ortenzio, Lori, Isabelle Ribot, Bonnie Kahlon, Benoit Bertrand, Emmy Bocaege, Emeline Raguin, Annabelle Schattmann, and Megan Brickley. 2018. The rachitic tooth: The use of radiographs as a screening technique. *International Journal of Paleopathology* 23:32–42. DOI: 10.1016/j.ijpp.2017.10.001.
- Duxfield, Tori, Rebecca Kinaston, Charlotte L. King, Peter Petchey, Geoff Nowell, and Hallie R. Buckley. In review. Establishing a strontium isotope baseline in New Zealand for future archaeological migration studies: A case study. *Journal of Archaeological Science: Reports*.
- Edds, A. C., J. E. Walden, James P. Scheetz, Linda J. Goldsmith, Connie L. Drisko, and Paul D. Eleazer. 2005. Pilot study of correlation of pulp stones with cardiovascular disease. *Journal of Endodontics* 31(7): 504–506.
- Evans, J. A., Janet Montgomery, G. Wildman, and N. Boulton. 2010. Spatial variations in biosphere Sr-87/Sr-86 in Britain. *Journal of the Geological Society* 167(1):1–4. DOI: 10.1144/0016-76492009-090.SPECIAL.
- Fahy, Geraldine E., Chris Deter, Rosie Pitfield, Justyna J. Miszkiewicz, and Patrick Mahoney. 2017. Bone deep: Variation in stable isotope ratios and histomorphometric measurements of bone remodelling within adult humans. *Journal of Archaeological Science* 87:10–16. DOI: 10.1016/J.JAS.2017.09.009.
- Findlay, Robert Matthew, I. Michelle, K. Crow, M. Miller, and V. Galletly. 2016. *A History of the St. John's Burial Ground, Back Road, Tokomairiro, Otago*. Robert M. Findlay, Auckland.
- Finlay, Mark R. 1992. Quackery and cookery: Justus von Liebig's extract of meat and the theory of nutrition in the Victorian age. *Bulletin of the History of Medicine* 66(3):404–418.
- Fuller, Benjamin T., James L. Fuller, Nancy E. Sage, David A. Harris, Tasmin C. O'Connell, and Robert E. M. Hedges. 2005. Nitrogen balance and $\delta^{15}\text{N}$: Why you're not what you eat during nutritional stress. *Rapid Communications in Mass Spectrometry* 19(18):2497–2506. DOI: 10.1002/rcm.2090.
- Garland, Jesse. 2012. *Medicating Miners: Historical Archaeology of the St. Bathans Cottage Hospital*. M.A. thesis, University of Otago, Dunedin.
- Giuliani, Nicola., Vittorio Rizzoli, and David G. Roodman. 2006. Multiple myeloma bone disease: Pathophysiology of osteoblast inhibition. *Blood* 108(13):3992–3996. DOI: 10.1182/blood-2006-05-026112.
- Giunta, John L. 1998. Dental changes in hypervitaminosis D. *Oral Surgery, Oral Medicine, Oral Pathology, Oral Radiology and Endodontology* 85(4):410–413.

- Goga, R., Nick P. Chandler, and Adeleke O. Oginni. 2008. Pulp stones: A review. *International Endodontic Journal* 41(6): 457–468. DOI: 10.1111/j.1365-2591.2008.01374.x.
- Grauer, Anne L. 2019. Circulatory, reticuloendothelial, and hematopoietic disorders. In *Ortner's Identification of Pathological Conditions in Human Skeletal Remains*, edited by Jane E. Buikstra. Academic Press, London, pp. 491–529.
- Greenspan, Adam. 1995. Bone island (enostosis): Current concept—A review. *Skeletal Radiology* 24(2):111–115. DOI: 10.1007/BF00198072
- Hedges, Robert E. M., John G. Clement, C. David L. Thomas, and Tamsin C. O'Connell. 2007. Collagen turnover in the adult femoral mid-shaft: Modeled from anthropogenic radiocarbon tracer measurements. *American Journal of Physical Anthropology* 133(2):808–816. DOI:10.1002/ajpa.20598.
- Hillson, Simon. 1996. *Dental Anthropology*. Cambridge University Press, Cambridge.
- Hocken, Thomas M. 1898. *Contributions to the Early History of New Zealand. (Settlement of Otago)*. Sampson, Low, Marston and Company, London.
- Holland, Peter. 2013. *Home in the Howling Wilderness: Settlers and the Environment in Southern New Zealand*. Auckland University Press, Auckland.
- Israel, Harold L., and Arnold Ostrow. 1969. Sarcoidosis and aspergilloma. *The American Journal of Medicine* 47(2):243–250.
- Jaffe, Henry L. 1972. *Metabolic, Degenerative, and Inflammatory Diseases of Bones and Joints*. Lee & Febiger, Philadelphia.
- Jannati, Reza, Mahdi Afshari, Mahmood Moosazadeh, Seyedeh Z. Allahgholipour, Milad Eidy, and Mojtaba Hajihoseini. 2019. Prevalence of pulp stones: A systematic review and meta-analysis. *Journal of Evidence-Based Medicine* 12(2):133–139. DOI: 10.1111/jebm.12331.
- Jørgkov, Marie L. S., and Darren R. Gröcke. 2017. Investigating adult diet during industrialization in Copenhagen based on stable isotope analysis of bone collagen and hair keratin. *Archaeological and Anthropological Sciences* 9(7):1327–1341. DOI: 10.1007/s12520-016-0373-5.
- Karakousis, Petro C., Noton K. Dutta, and Yukari C. Manabe. 2017. Clinical features and diagnosis of tuberculosis: Primary infection and progressive pulmonary tuberculosis. In *Handbook of Tuberculosis*, edited by Jacques H. Grosset and Richard E. Chaisson. Springer International Publishing, Cham, pp. 17–34.
- Katzenberg, Anne M., Ann D. Herring, and Shelley Saunders. 1996. Weaning and infant mortality: Evaluating the skeletal evidence. *American Journal of Physical Anthropology Supplement: Yearbook of Physical Anthropology* 101(S3):177–199.
- Keiser-Nielsen, S. 1971. Two-digit system of designating teeth. *International Dental Journal* 21:104–106.
- Kelley, Marc A., and Marc S. Micozzi. 1984. Rib lesions in chronic pulmonary tuberculosis. *American Journal of Physical Anthropology* 65(4):381–386. DOI: 10.1002/ajpa.1330650407.
- Khojastepour, Leila, Pegah Bronoosh, Shahdad Khosropanah, and Elham Rahimi. 2013. Can dental pulp calcification predict the risk of ischemic cardiovascular disease? *Journal of Dentistry of Tehran University of Medical Sciences* 10(5):456–60.
- Kinaston, Rebecca L., Anna Willis, Justyna J. Miszkiewicz, Monica Tromp, and Marc F. Oxenham. 2019. The dentition: development, disturbance, diet and chemistry. In *Identification of Pathological Conditions in Human Skeletal Remains*, edited by Jane E. Buikstra. Academic Press, London, pp. 749–797.
- King, Charlotte L., Peter Petchey, Rebecca Kinaston, Darren R. Gröcke, Andrew R. Millard, Angela Walhalla, Tom Brooking, Elizabeth Matisoo-Smith, Hallie R. Buckley. In review. A land of plenty? Colonial diet in rural New Zealand. *Historical Archaeology*.
- Landon, David B., and Timothy A. Tumberg. 1996. Archaeological perspectives on the diffusion of technology: An example from the Ohio Trap Rock Mine Site. *The Journal of the Society for Industrial Archeology* 22(2):40–57.
- Larsen, Clark S. 2015. *Bioarchaeology: Interpreting Behaviour from the Human Skeleton*. Cambridge University Press, Cambridge.
- Leach, Helen. 2010. Cookery in the colonial era (1769–1899). In *From Kai to the Kiwi Kitchen: New Zealand Culinary Traditions and Cookbooks*, edited by Helen Leach. Otago University Press, Dunedin, pp. 31–48.
- Lee-Thorp, Julia A. 2008. On isotopes and old bones. *Archaeometry* 50(6):925–950. DOI: 10.1111/j.1475-4754.2008.00441.x.
- Lomax, Elizabeth. 1973. The uses and abuses of opiates in nineteenth-century England. *Bulletin of the History of Medicine* 47(2):167–176. DOI: 10.2307/44447528.
- Longin, R. 1971. New method of collagen extraction for radiocarbon dating. *Nature* 230(5291):241–242. DOI: 10.1038/230241a0.
- Lovejoy, C. Owen, Richard S. Meindl, Thomas R. Pryzbeck, and Robert P. Mensforth. 1985. Chronological metamorphosis of the auricular surface of the ilium: A new method for the determination of adult skeletal age at death. *American Journal of Physical Anthropology* 68(1):15–28. DOI: 10.1002/ajpa.1330680103.
- Mackay, Duncan. 1992. *Frontier New Zealand: The Search for Eldorado*. Harper Collins, Auckland.
- Madkour, M. Monir. 2004. Primary tuberculosis in adults. In *Tuberculosis*, edited by M. Monir Madkour. Springer-Verlag Berlin, Heidelberg, pp. 265–272.
- Madkour, M. Monir, Y. Abusabaah, Ali B. Mousa, and Ali A. Masoud. 2004. Post-primary tuberculosis. In *Tuberculosis*, edited by M. Monir Madkour. Springer-Verlag Berlin, Heidelberg, pp. 313–327.
- Maher, Dermot. 2009. Clinical features and index of suspicion in adults (HIV-negative and HIV-positive). In *Tuberculosis: A Comprehensive Clinical Reference*, edited by H. Simon Schaaf and Alimuddin Zuma. Elsevier, Amsterdam, pp. 164–168.
- Makarewicz, Cheryl A., and Judith Sealy. 2015. Dietary reconstruction, mobility, and the analysis of ancient skeletal tissues: Expanding the prospects of stable isotope research in archaeology. *Journal of Archaeological Science* 56:146–158. DOI: 10.1016/j.jas.2015.02.035.
- Marsh, Philip D. 2010. Microbiology of dental plaque biofilms and their role in oral health and caries. *Dental Clinics* 54(3):441–454.
- McDonald, K. C. 1965. *A Century of Civic Enterprise: History of Dunedin*. Dunedin City Corporation, Dunedin.
- Mekota, Anna-Maria, Gisela Grupe, Sandra Ufer, and Ullrich Cuntz. 2006. Serial analysis of stable nitrogen and carbon isotopes in hair: Monitoring starvation and recovery phases of patients suffering from anorexia nervosa. *Rapid Communications in Mass Spectrometry* 20(10):1604–1610. DOI: 10.1002/rcm.2477.
- Montgomery, Janet. 2010. Passports from the past: Investigating human dispersals using strontium isotope analysis of tooth enamel. *Annals of Human Biology* 37(3):325–346. DOI: 10.3109/03014461003649297.
- Montgomery, Janet., Jane A. Evans, Simon R. Chenery, Vanessa Pashley, and Kristina Killgrove. 2010. “Gleaming, white and deadly”: Using lead to track human exposure and geographic origins in the Roman period in Britain. *Journal of Roman Archaeology* 78:199–226.
- Moulding, Thomas. 1994. Pathophysiology and immunology: Clinical aspects. In *Tuberculosis*, edited by David Schlossberg. Springer-Verlag, New York, pp. 41–50.
- New Zealand Ministry of Health. 2012. Brucellosis. <https://www.health.govt.nz/our-work/diseases-and-conditions/communicable-disease-control-manual/brucellosis>. Accessed July 1, 2019.

- O’Connell, Tasmin C., Robert E. M. Hedges, M. A. Healey, and Alistair H. R. W. Simpson. 2001. Isotopic comparison of hair, nail and bone: Modern analyses. *Journal of Archaeological Science* 28(11):1247–1255. DOI: 10.1006/JASC.2001.0698
- Olssen, Erik. 1984. *A History of Otago*. John McIndoe, Dunedin.
- Ortner, Donald J. 2003. *Identification of Pathological Conditions in Human Skeletal Remains*. Academic Press, San Diego.
- Osoba, A. Olu. 2004. Microbiology of tuberculosis. In *Tuberculosis*, edited by M. Monir Madkour. Springer-Verlag Berlin, Heidelberg, pp. 115–134.
- Petchey, Peter, Hallie R. Buckley, Rebecca R. Kinaston, and Baylee Smith. 2017. A nineteenth century settlers’ graveyard: Preliminary report on the excavation of St. John’s Cemetery, Back Road, Milton, Otago. *Archaeology in New Zealand* 60(1):20–31.
- Petchey, Peter, Hallie R. Buckley, and Rachel M. Scott. 2018. Life, death, and care on the Otago goldfields: A preliminary glimpse. *Journal of Pacific Archaeology* 9(2):44–58.
- Philips, Jennifer A., and Joel D. Ernst. 2012. Tuberculosis pathogenesis and immunity. *Annual Review of Pathology: Mechanisms of Disease* 7(1):353–384. DOI: 10.1146/annurev-pathol-011811-132458.
- Prates, Carlos, Sandra Sousa, Carlos Oliveira, and Salima Ikram. 2011. Prostate metastatic bone cancer in an Egyptian Ptolemaic mummy: A proposed radiological diagnosis. *International Journal of Paleopathology* 1(2):98–103. DOI: 10.1016/j.ijpp.2011.09.002.
- Resnick, Donald, and Gen Niwayama. 1995a. Osteomyelitis, septic arthritis, and soft tissue infection: Organisms. In *Diagnosis of Bone and Joint disorders*, 3rd ed., edited by Donald Resnick. W.B. Saunders, Philadelphia, pp. 2448–2558.
- Resnick, Donald, and Gen Niwayama. 1995b. Skeletal metastases. In *Diagnosis of Bone and Joint Disorders*, 3rd ed., edited by Donald Resnick. W.B. Saunders, Philadelphia, pp. 3991–4064.
- Resnick, Donald, and Gen Niwayama. 1995c. Sarcoidosis. In *Diagnosis of Bone and Joint Disorders*, 3rd ed., edited by Donald Resnick. W.B. Saunders, Philadelphia, pp. 4333–4352.
- Riva, Michele A. 2014. From milk to rifampicin and back again: History of failures and successes in the treatment for tuberculosis. *The Journal of Antibiotics* 67(9):661–665. DOI: 10.1038/ja.2014.108.
- Santos, Ana L., and Charlotte A. Roberts. 2006. Anatomy of a serial killer: Differential diagnosis of tuberculosis based on rib lesions of adult individuals from the Coimbra identified skeletal collection, Portugal. *American Journal of Physical Anthropology* 130(1):38–49. DOI 10.1002/ajpa.20160.
- Schwenk, Achim, and Derek C. Macallan. 2000. Tuberculosis, malnutrition and wasting. *Current Opinion in Clinical Nutrition and Metabolic Care* 3(4): 285–291.
- Shah, Maunank, and Natasha Chida. 2017. Extrapulmonary tuberculosis. In *Handbook of Tuberculosis*, edited by Jacques H. Grosset and Richard E. Chaisson. Springer International Publishing, Cham, pp. 91–118.
- Smith, B. Holly. 1984. Patterns of molar wear in hunter-gatherers and agriculturalists. *American Journal of Physical Anthropology* 63(1):39–56. DOI: 10.1002/ajpa.1330630107.
- Smith, Ian, and Jessie Garland. 2012. Archaeology of St. Bathans Cottage Hospital, Central Otago, New Zealand. *Australasian Historical Archaeology* 30:52–62.
- MacBearn Stewart, Francis. 1875. “Medical Officer of Health, Milton, to His Worship the Mayor.” In: “Reports from the Boards of Health in the Various Provinces,” H-22, AJHR, p. 20.
- Sparks, Jeffry A., Jakob I. McSparron, Nehal Shah, Piran Aliabadi, Vera Paulson, Christopher H. Fanta, and Jonathan S. Coblyn. 2014. Osseous sarcoidosis: Clinical characteristics, treatment, and outcomes—Experience from a large, academic hospital. *Seminars in Arthritis and Rheumatism* 44(3):371–379. DOI: 10.1016/j.semarthrit.2014.07.003.
- Sumpter, D. J., and J. J. Lewis. 1949. *Faith and Toil: The Story of Tokomairiro*. Whitcombe and Tombs Limited, Christchurch.
- Suzuki, Takao. 1987. Paleopathological study on a case of osteosarcoma. *American Journal of Physical Anthropology* 74(3):309–318. DOI: 10.1002/ajpa.1330740305.
- Takata, Shinjiro, and Natsuo Yasui. 2001. Disuse osteoporosis. *The Journal of Medical Investigation* 48(3–4):147–156.
- Tiemersma, Edine W., Marieke J. van der Werf, Martien W. Borgdorff, Brian G. Williams, and Nico J. D. Nagelkerke. 2011. Natural history of tuberculosis: Duration and fatality of untreated pulmonary tuberculosis in HIV negative patients: A systematic review. *PLoS ONE* 6(4):e17601. DOI: 10.1371/journal.pone.0017601.
- Tieszen, Larry L., and Tim Fagre. 1993. Effect of diet quality and composition on the isotopic composition of respiratory CO₂, bone Collagen, bioapatite, and soft tissues. In *Prehistoric Human Bone*, edited by Joseph B. Lambert and Gisela Grupe. Springer, Berlin, pp. 121–155.
- Tilley, Lorna. 2015. *Theory and Practice in the Bioarchaeology of Care*. Springer, Heidelberg.
- Tilley, Lorna, and Tony Cameron. 2014. Introducing the Index of Care: A web-based application supporting archaeological research into health-related care. *International Journal of Paleopathology* 6:5–9. DOI: 10.1016/j.ijpp.2014.01.003.
- Tilley, Lorna, and Marc F. Oxenham. 2011. Survival against the odds: Modeling the social implications of care provision to seriously disabled individuals. *International Journal of Paleopathology* 1(1):35–42. DOI: 10.1016/j.ijpp.2011.02.003.
- Treasure, Edward R., Mike J. Church, and Darren R. Gröcke. 2016. The influence of manuring on stable isotopes ($\delta^{13}\text{C}$ and $\delta^{15}\text{N}$) in Celtic bean (*Vicia faba* L.): Archaeobotanical and palaeodietary implications. *Archaeological and Anthropological Sciences* 8(3):555–562. DOI: 10.1007/s12520-015-0243-6.
- Trotter, Mildred, and Goldine C. Gleser. 1958. A re-evaluation of estimation of stature based on measurements of stature taken during life and of long bones after death. *American Journal of Physical Anthropology* 16(1):79–123.
- Tuli, S. M. 2016. *Tuberculosis of the Skeletal System: Bones, Joints, Spine, and Bursal Sheaths*. Jaypee Brothers Medical Publishers, New Delhi.
- Vibhute, Nupura A., Aniket H. Vibhute, Rajendra T. Daule, Puja P. Bansal, and Aditi Mahalle. 2016. Hard facts about stones: Pulpal calcifications: A review. *Journal of Patient Care* 2(1):2–4. DOI: 10.4172/2573-4598.1000105.
- Vlok, Melandri, Victor Paz, Rebecca Crozier, and Marc Oxenham. 2017. A new application of the bioarchaeology of care approach: A case study from the Metal Period, the Philippines. *International Journal of Osteoarchaeology* 27(4):662–671. DOI: 10.1002/oa.2588
- Waldron, Tony. 2007. *Paleoepidemiology*. Left Coast Press, Walnut Creek.
- Warinner, Christina, and Noreen Tuross. 2009. Brief communication: Tissue isotopic enrichment associated with growth depression in a pig: Implications for archaeology and ecology. *American Journal of Physical Anthropology* 141(3):486–493. DOI: 10.1002/ajpa.21222.
- White, Paul J. 2017. *The Archaeology of American Mining*. University Press of Florida, Gainesville.
- Wilbur, Alica K., and Jane E. Buikstra. 2006. Patterns of tuberculosis in the Americas: How can modern biomedicine inform the ancient past? *Memórias Do Instituto Oswaldo Cruz* 101: 59–66. DOI: 10.1590/S0074-02762006001000011.

- Wollschlager, Christine, and Faroque Khan. 1984. Aspergillomas complicating sarcoidosis. *Chest* 86(4):585–588. DOI: 10.1378/chest.86.4.585.
- Wood, James W., George R. Milner, Henry C. Harpending, and Kenneth M. Weiss. 1992. The osteological paradox: Problems of inferring prehistoric health from skeletal samples. *Current Anthropology* 33(4):343–370.
- Woodward, Alistair, and Tony Blakely. 2014. *The Healthy Country? A History of Life and Death in New Zealand*. Auckland University Press, Auckland.
- World Health Organization. 2009. *WHO Policy on TB Infection Control in Health-Care Facilities, Congregate Settings, and Households*. WHO, Geneva.
- Yaussy, Samantha L., Sharon N. DeWitte, and Rebecca C. Redfern. 2016. Frailty and famine: Patterns of mortality and physiological stress among victims of famine in medieval London. *American Journal of Physical Anthropology* 160(2):272–283. DOI: 10.1002/ajpa.22954.
- Zaura, Egija, and Jacob M. Ten Cate. 2015. Towards understanding oral health. *Caries Research* 49:55–61.